

UPPER BACK PRESSURE WOUND



- ◆ An 84 years old patient
- ◆ After long hospitalization pressure wounds appeared at the upper back and lower extremities

► BEFORE TREATMENT



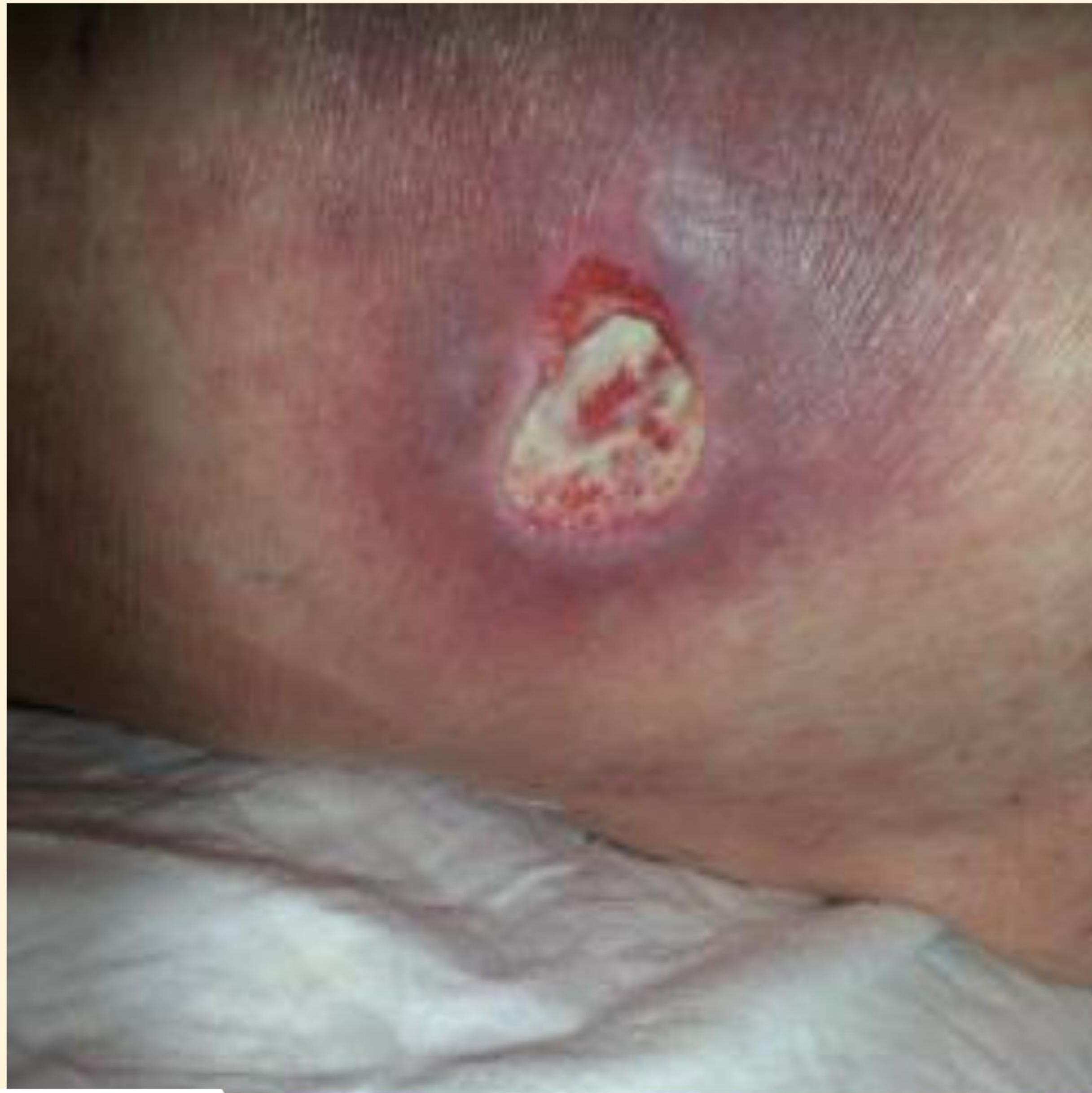

► WEEK 1



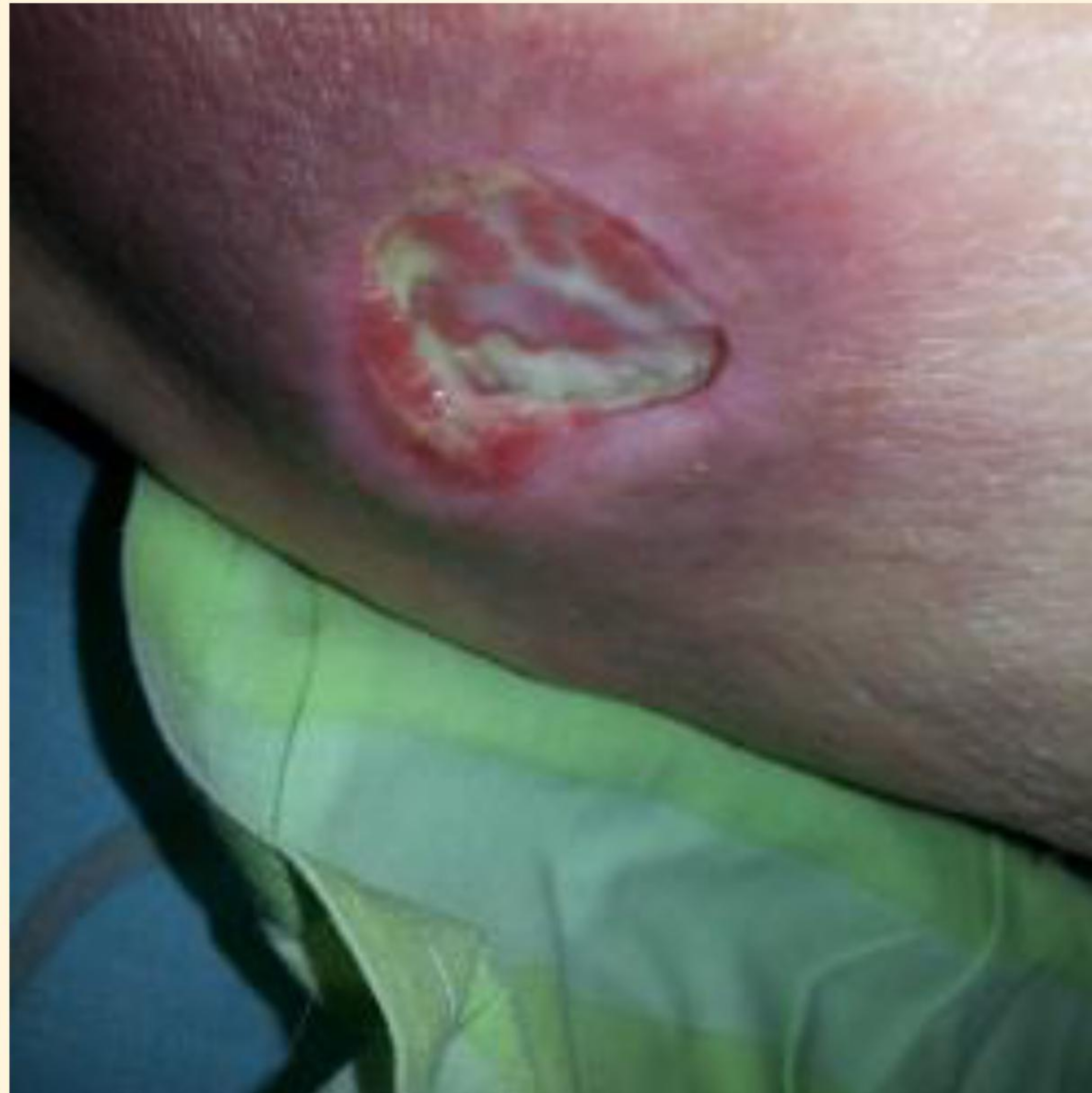

► WEEK 2



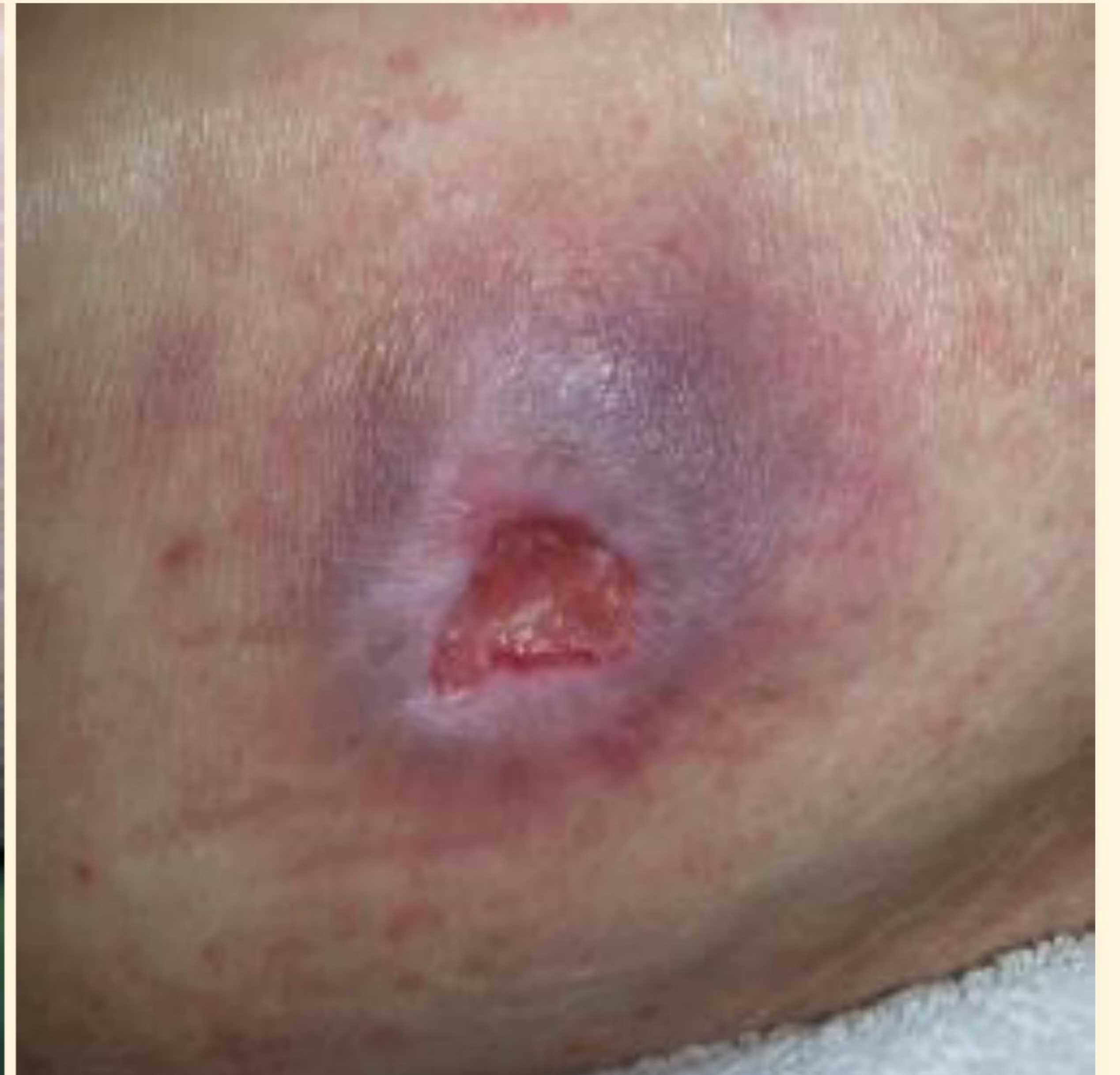

► WEEK 3



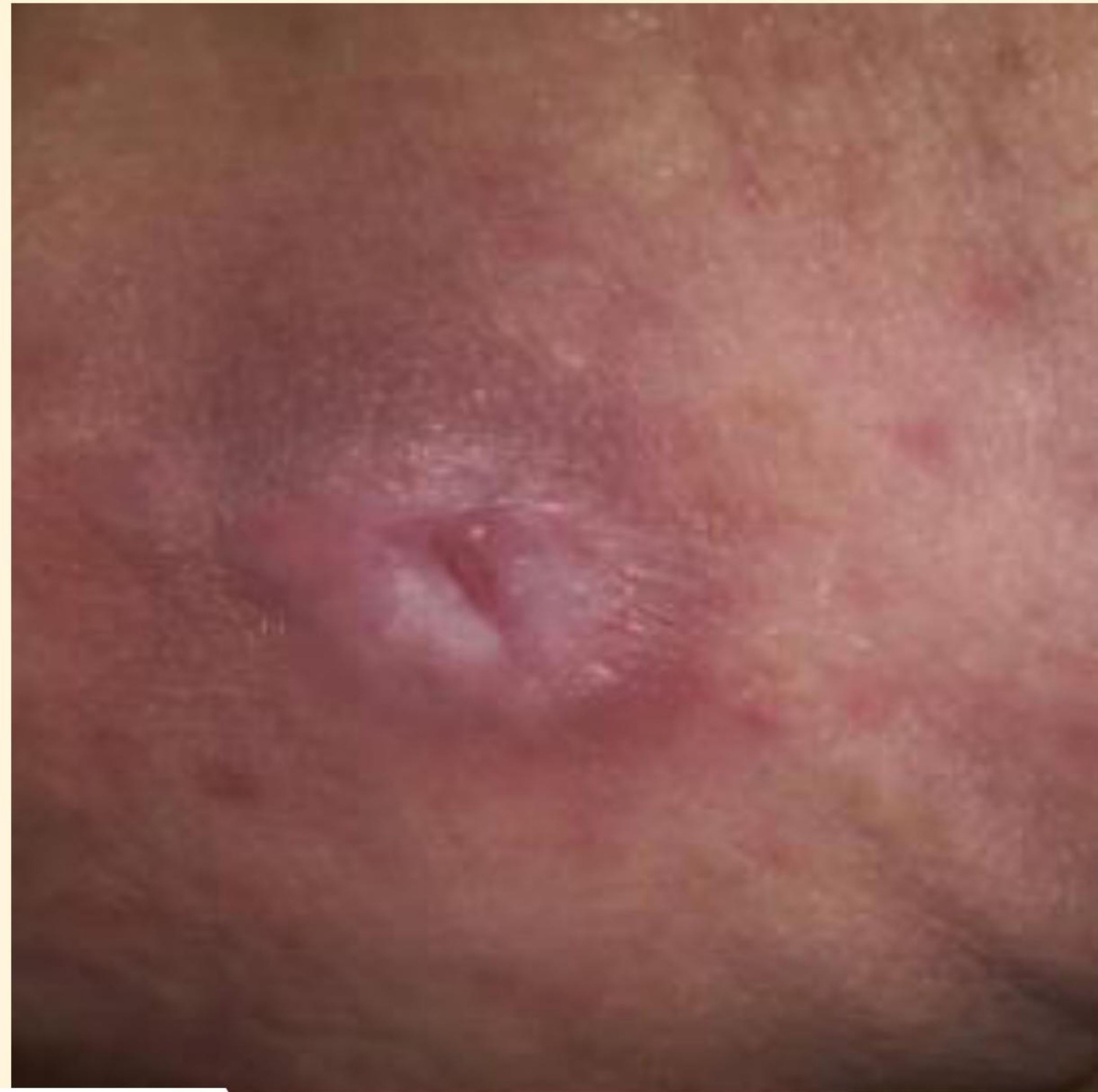

► WEEK 5

