

Diabetic ulcer



- ◆ A 52 years old diabetic patient
- ◆ Had a thumb and partial foot amputation
- ◆ Treated with Dermaden once a day

► BEFORE TREATMENT



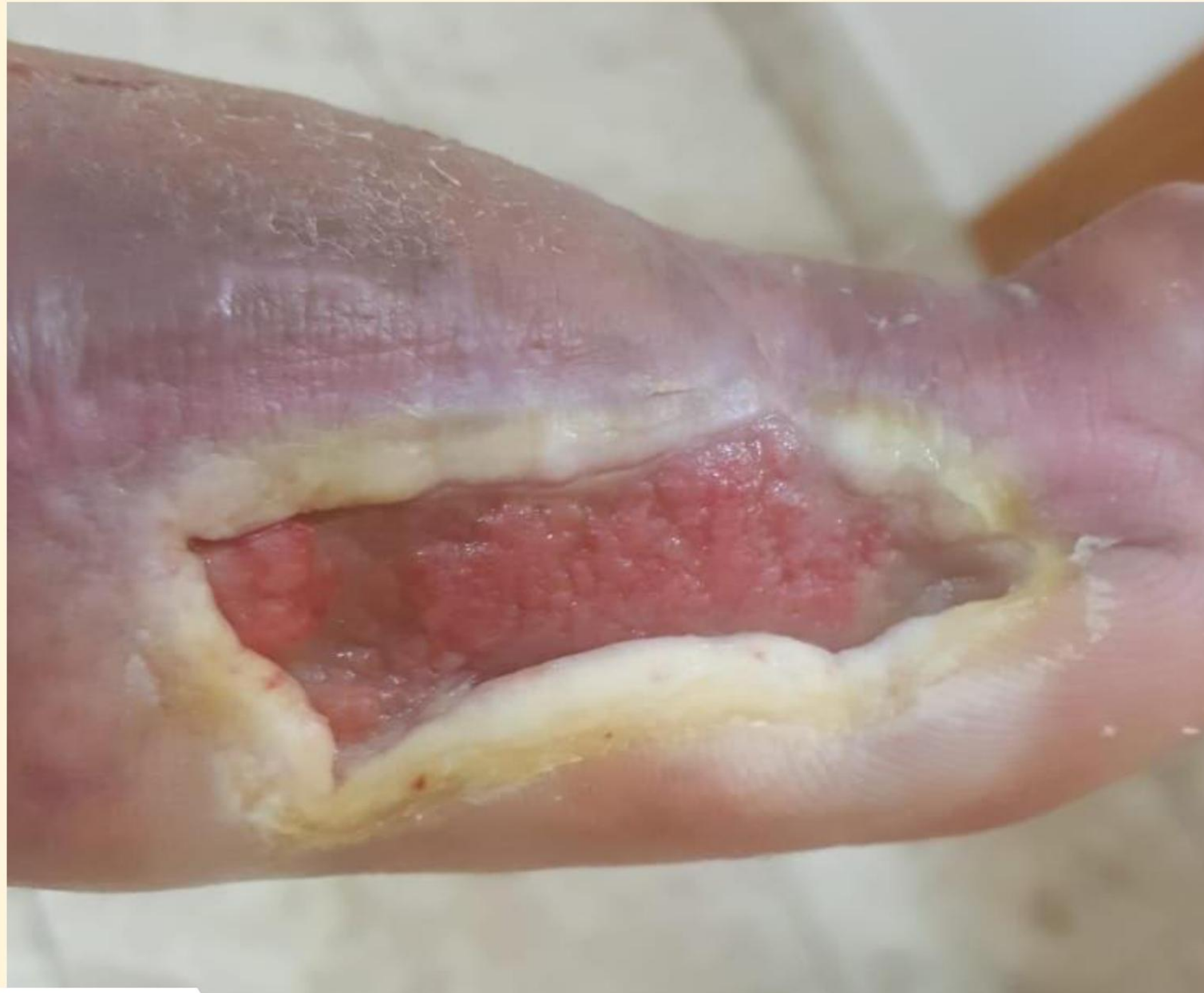

► WEEK 1



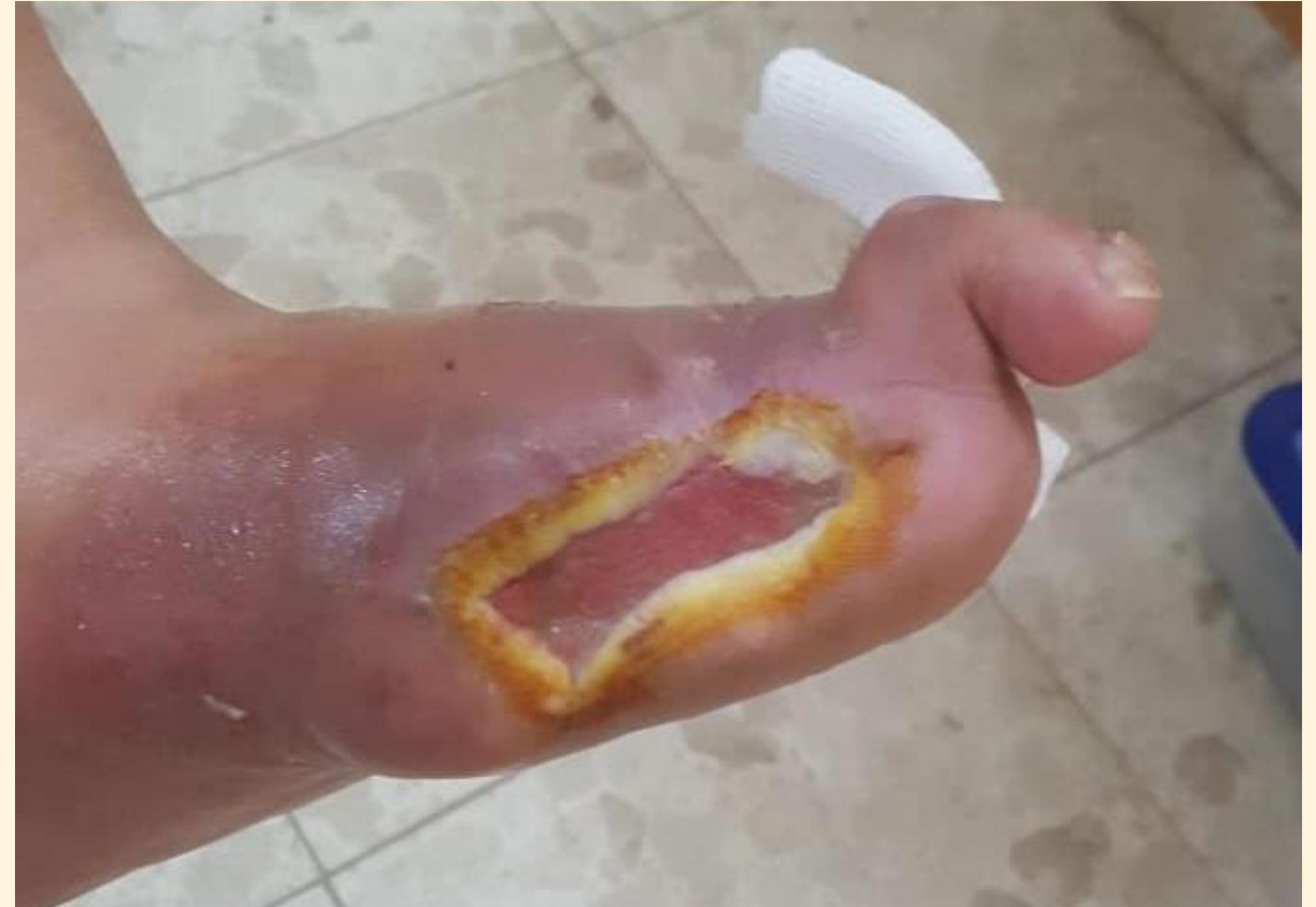

► WEEK 2



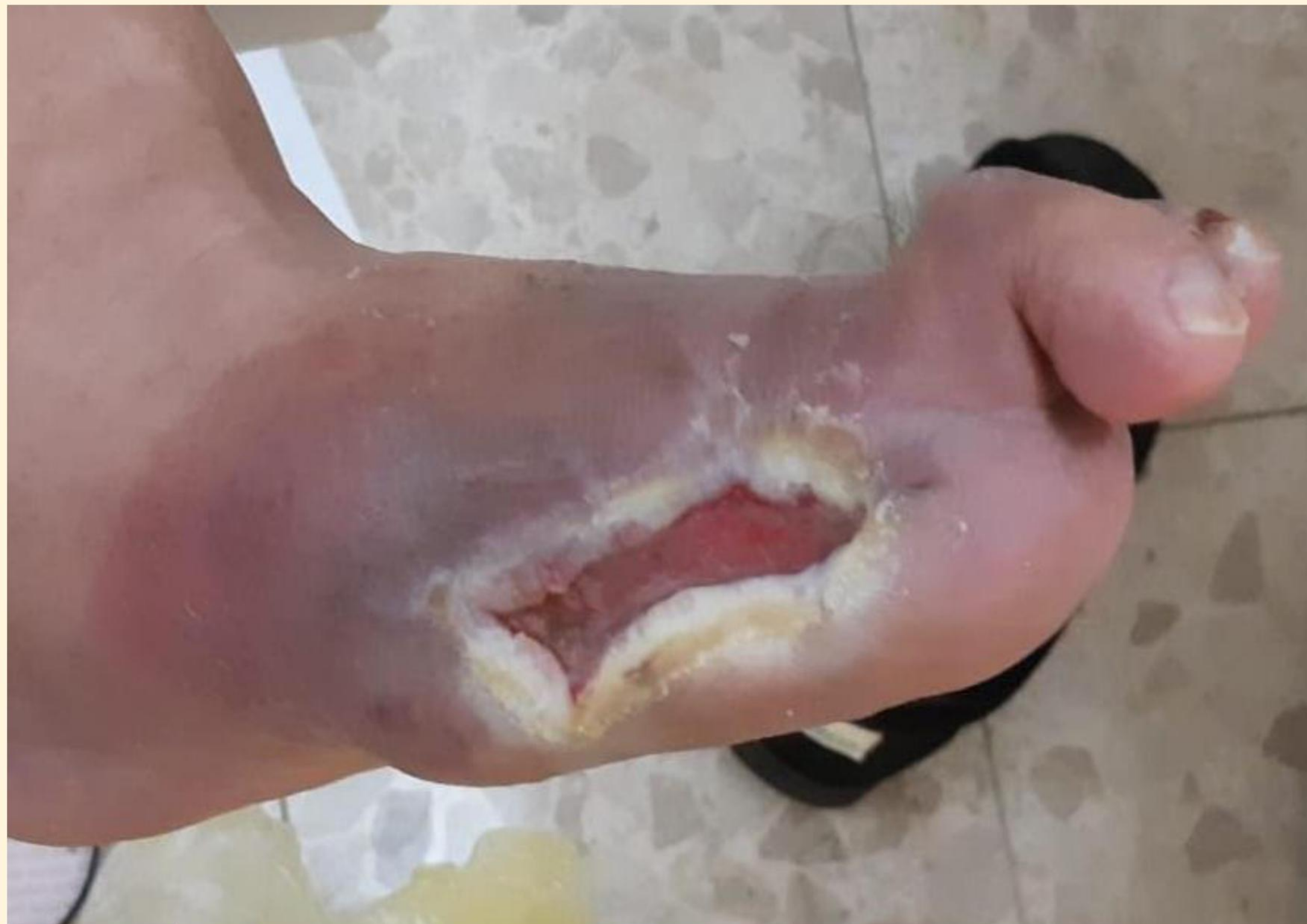

► WEEK 3



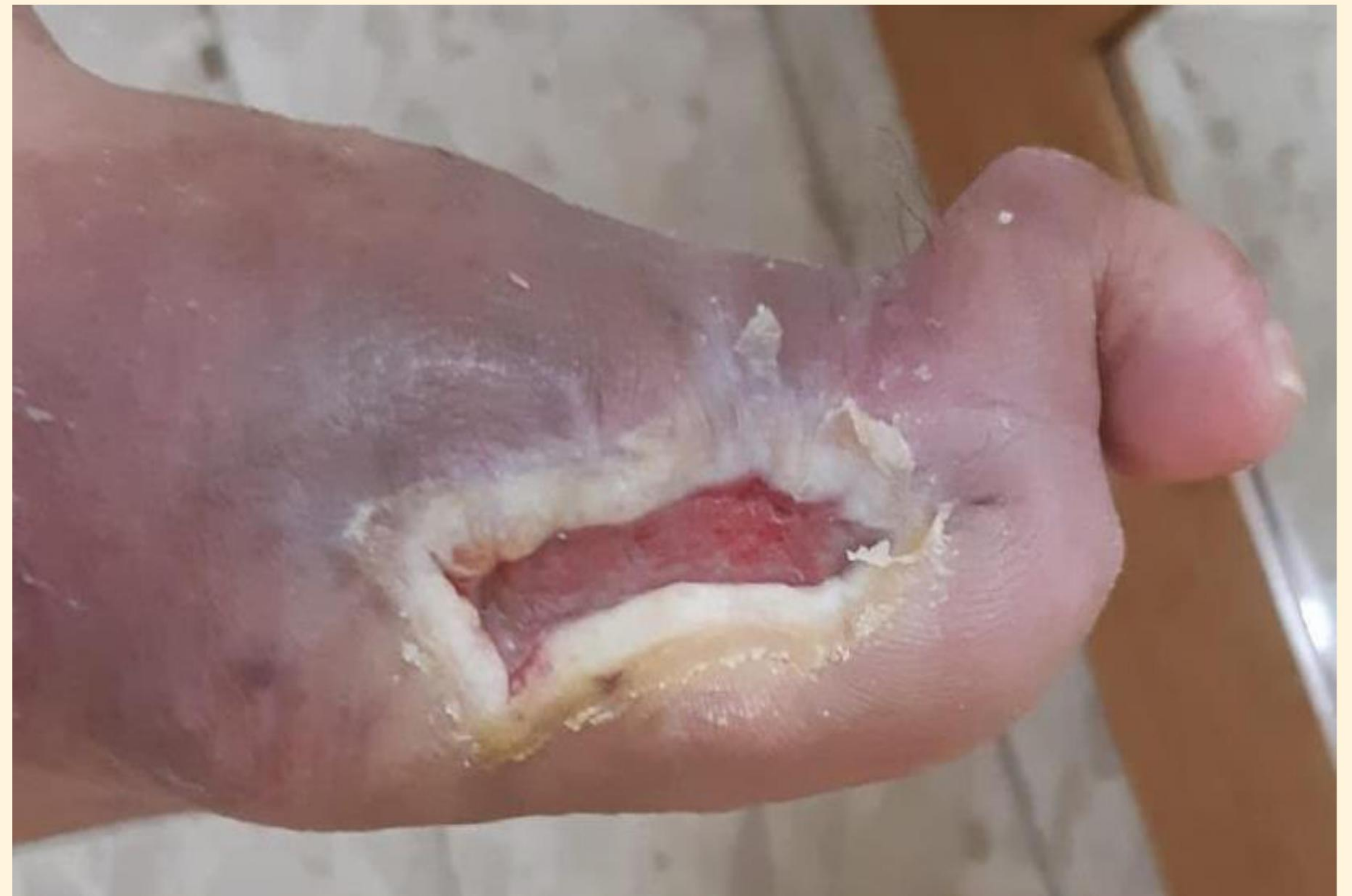

► WEEK 4



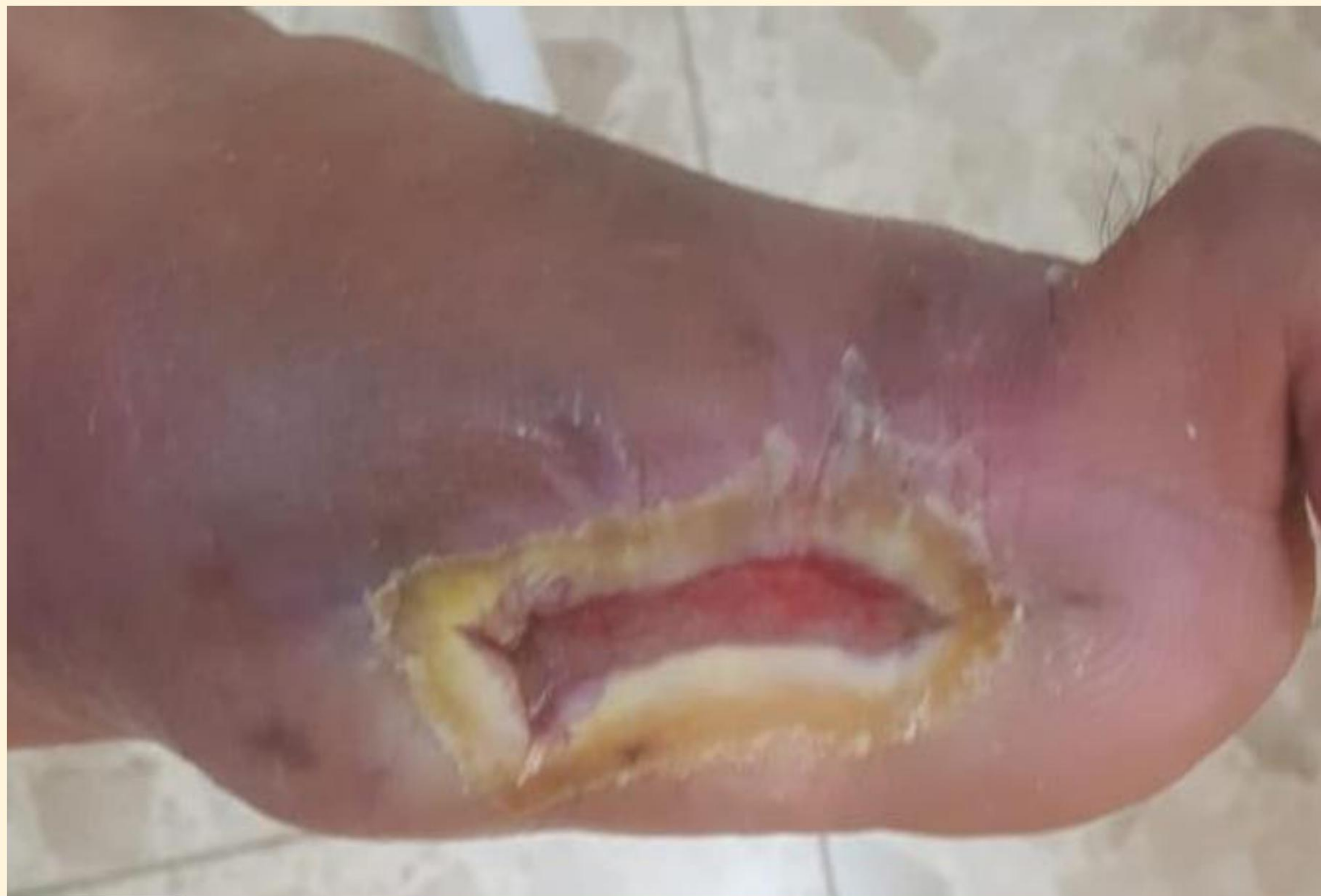

► WEEK 5



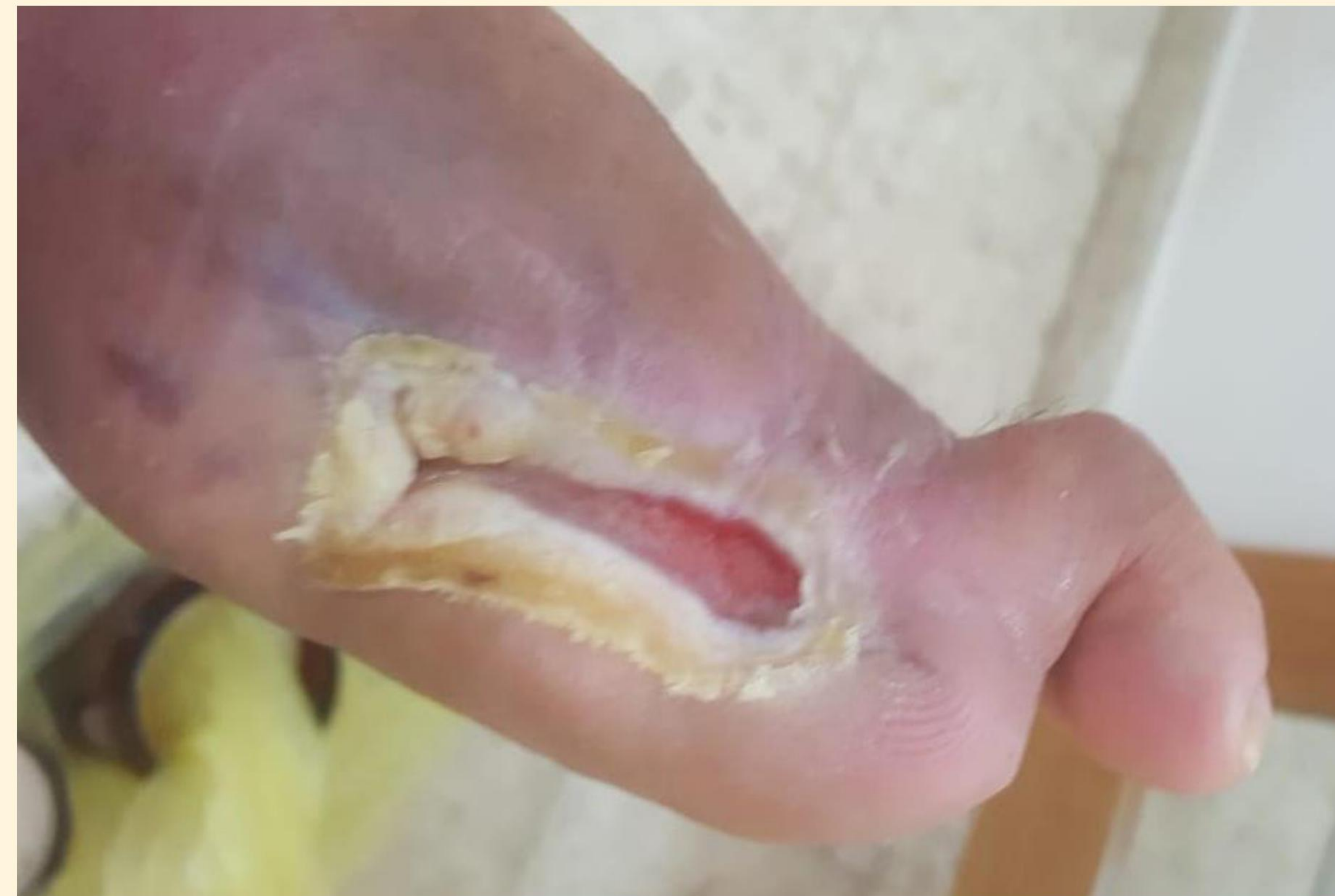

► WEEK 6



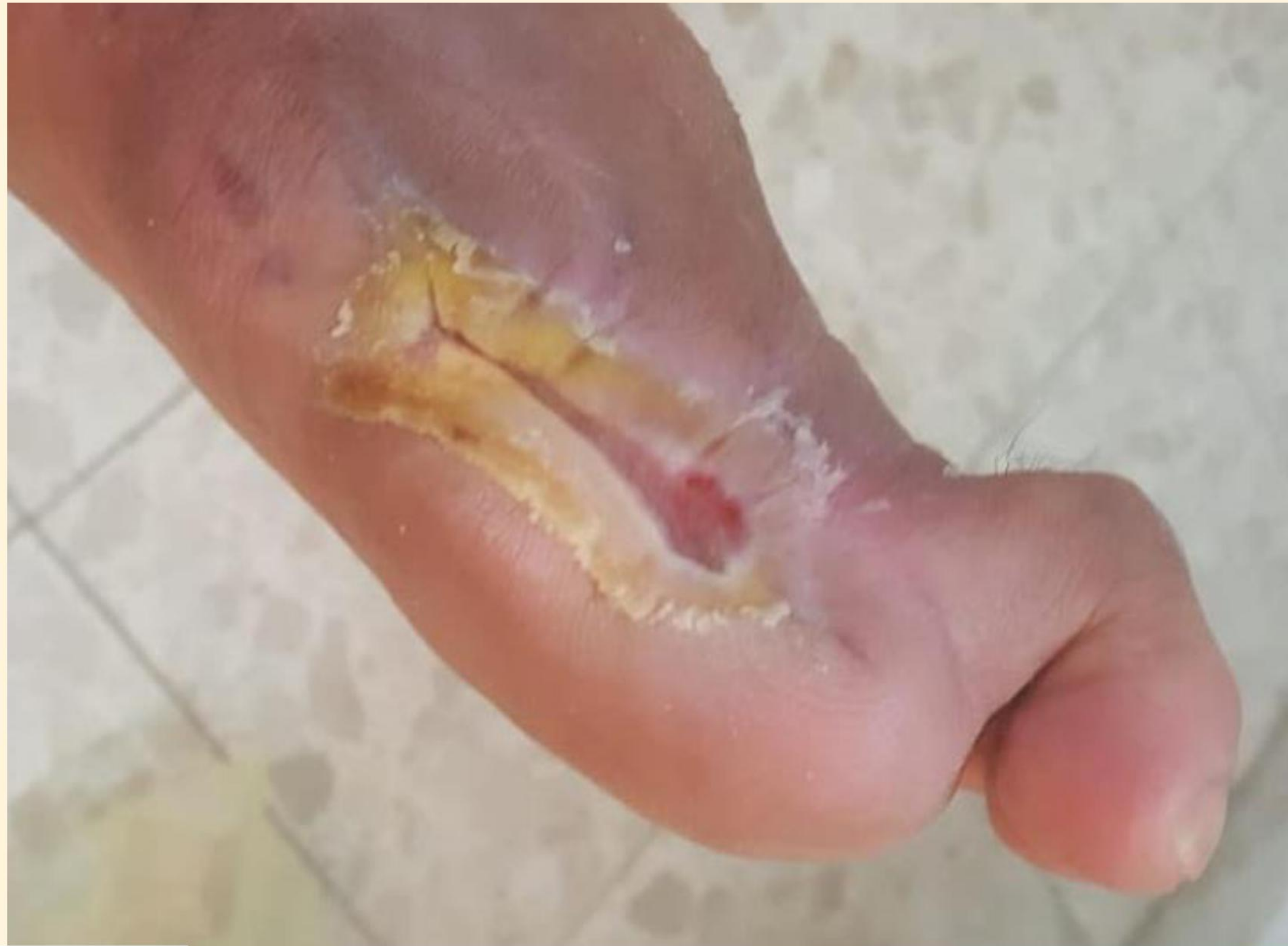

► WEEK 7



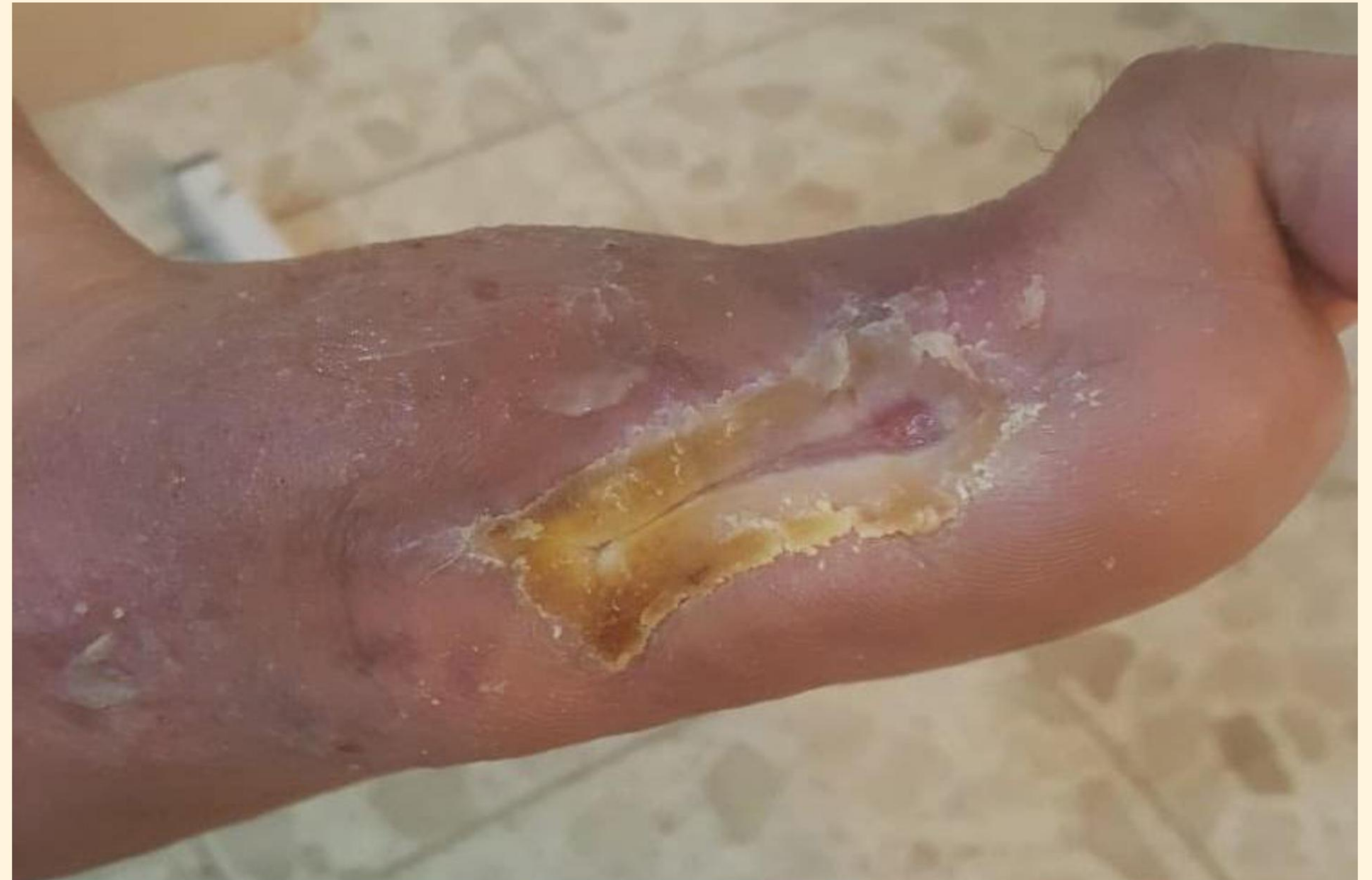

► BEFORE TREATMENT



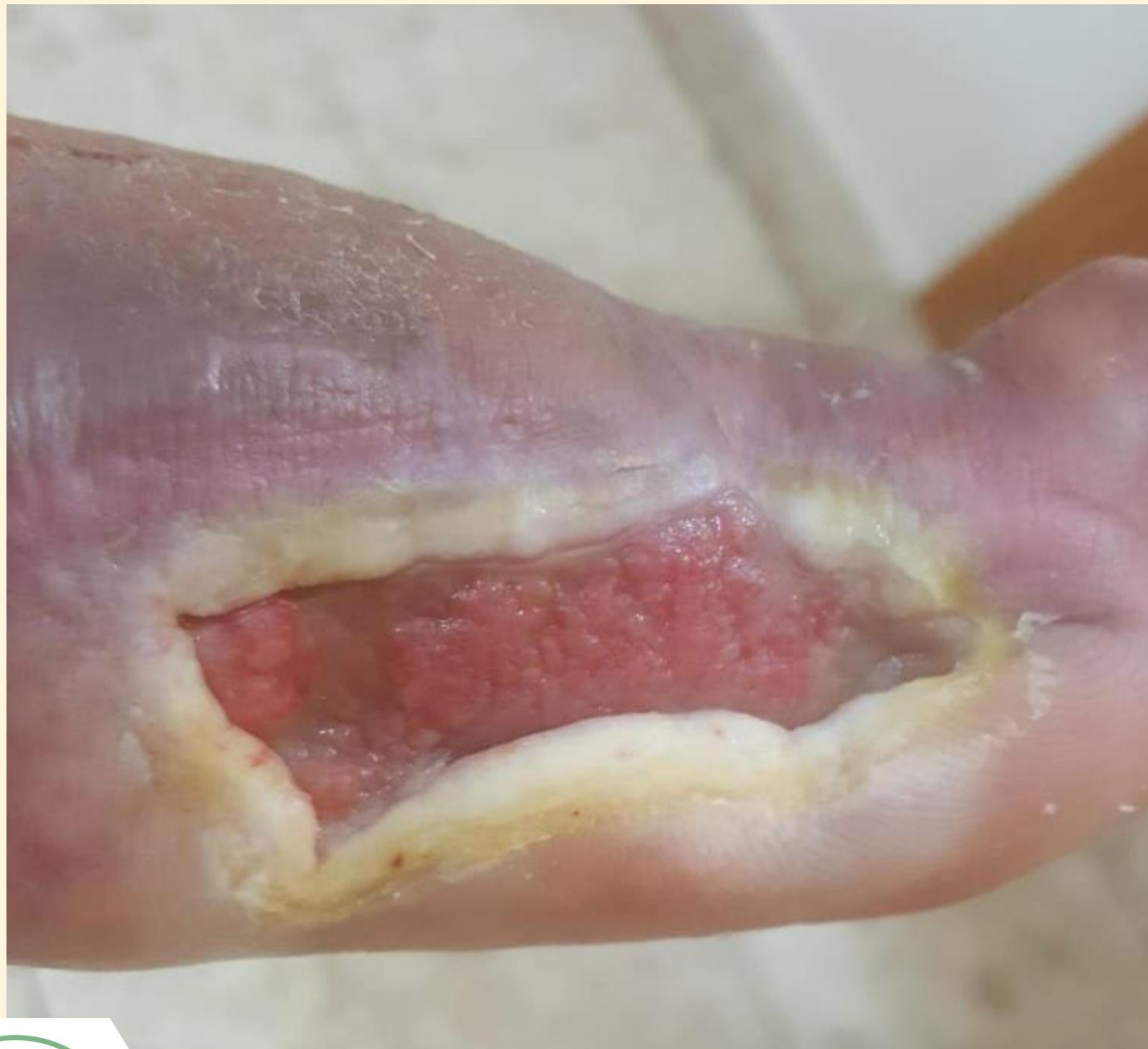

► WEEK 8

