

FOOT PRESSURE WOUND



- ◆ An 60 years old Polio paralytic patient
- ◆ Suffers from a chronic wound for 5 years
- ◆ Was scheduled for amputation due to the severe contamination

► BEFORE TREATMENT



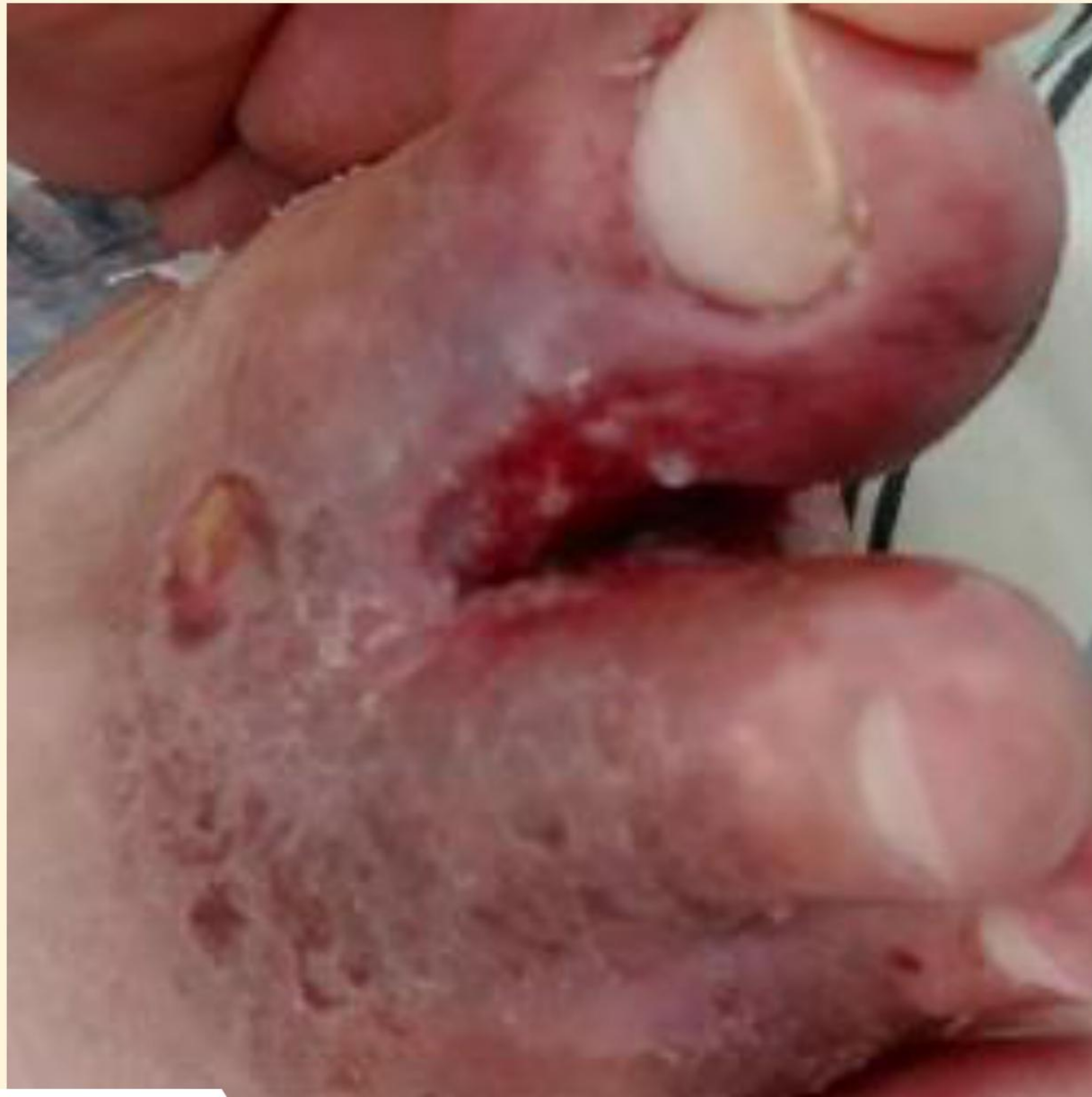

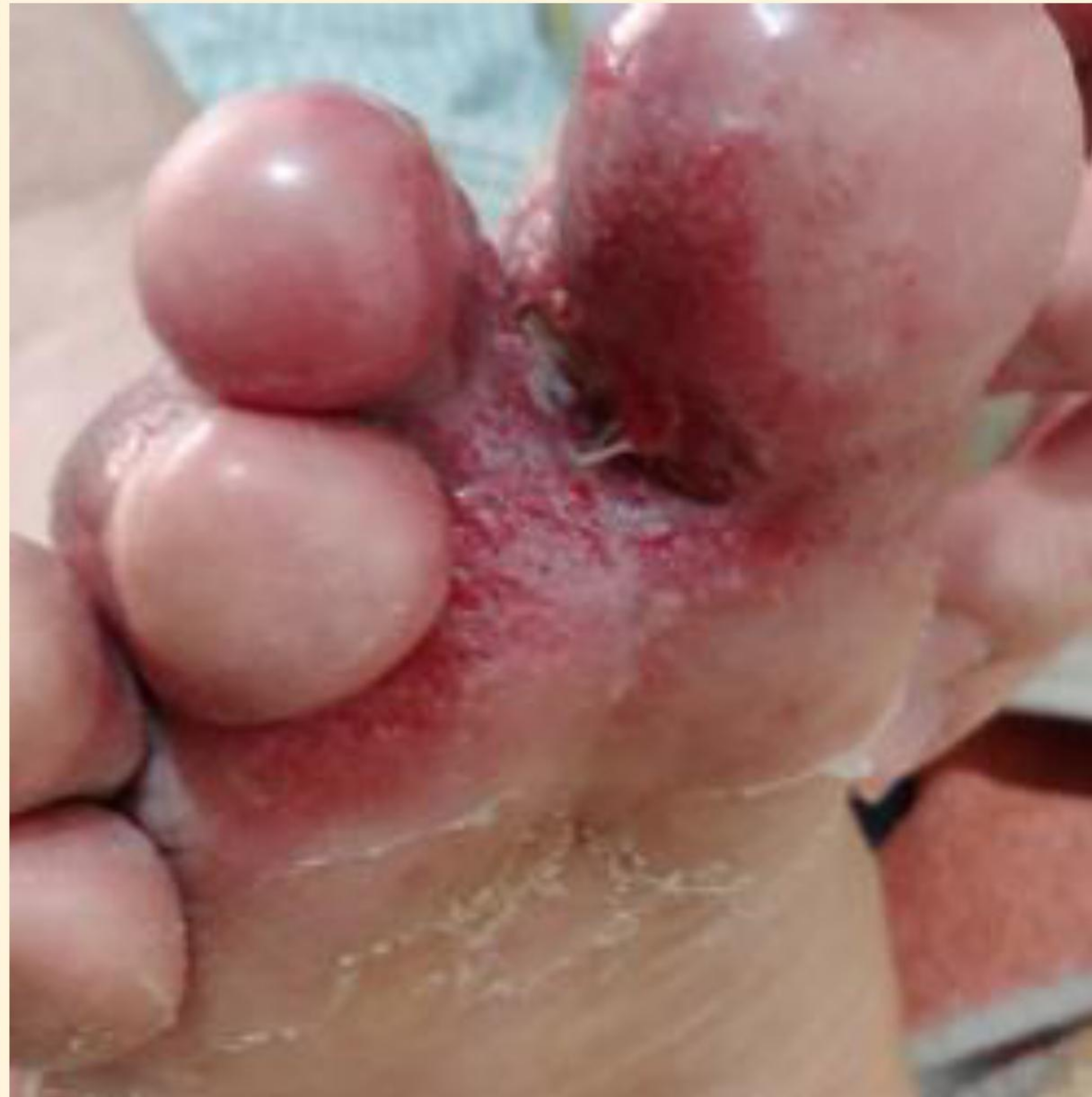

► WEEK 1



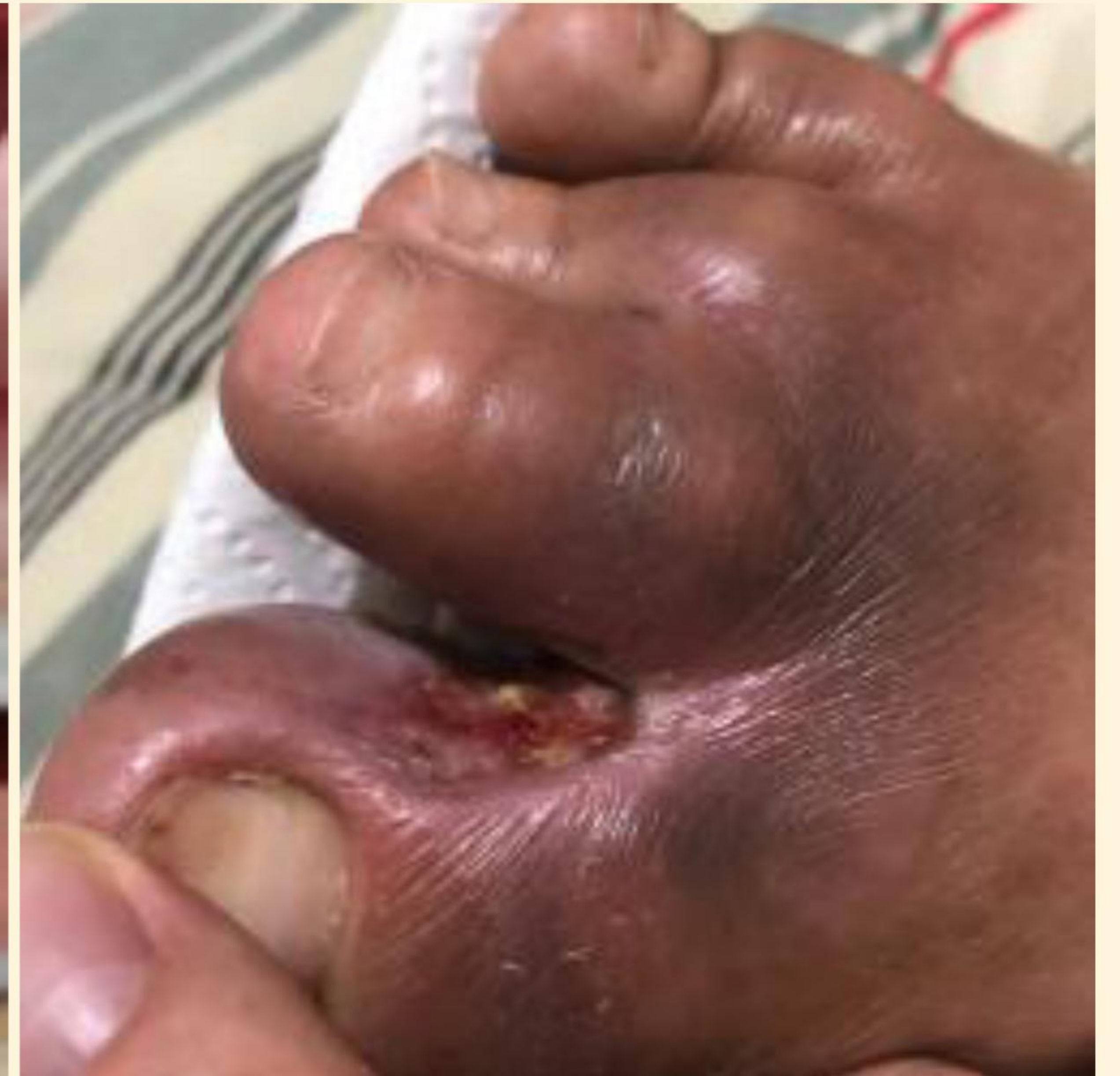

► WEEK 2



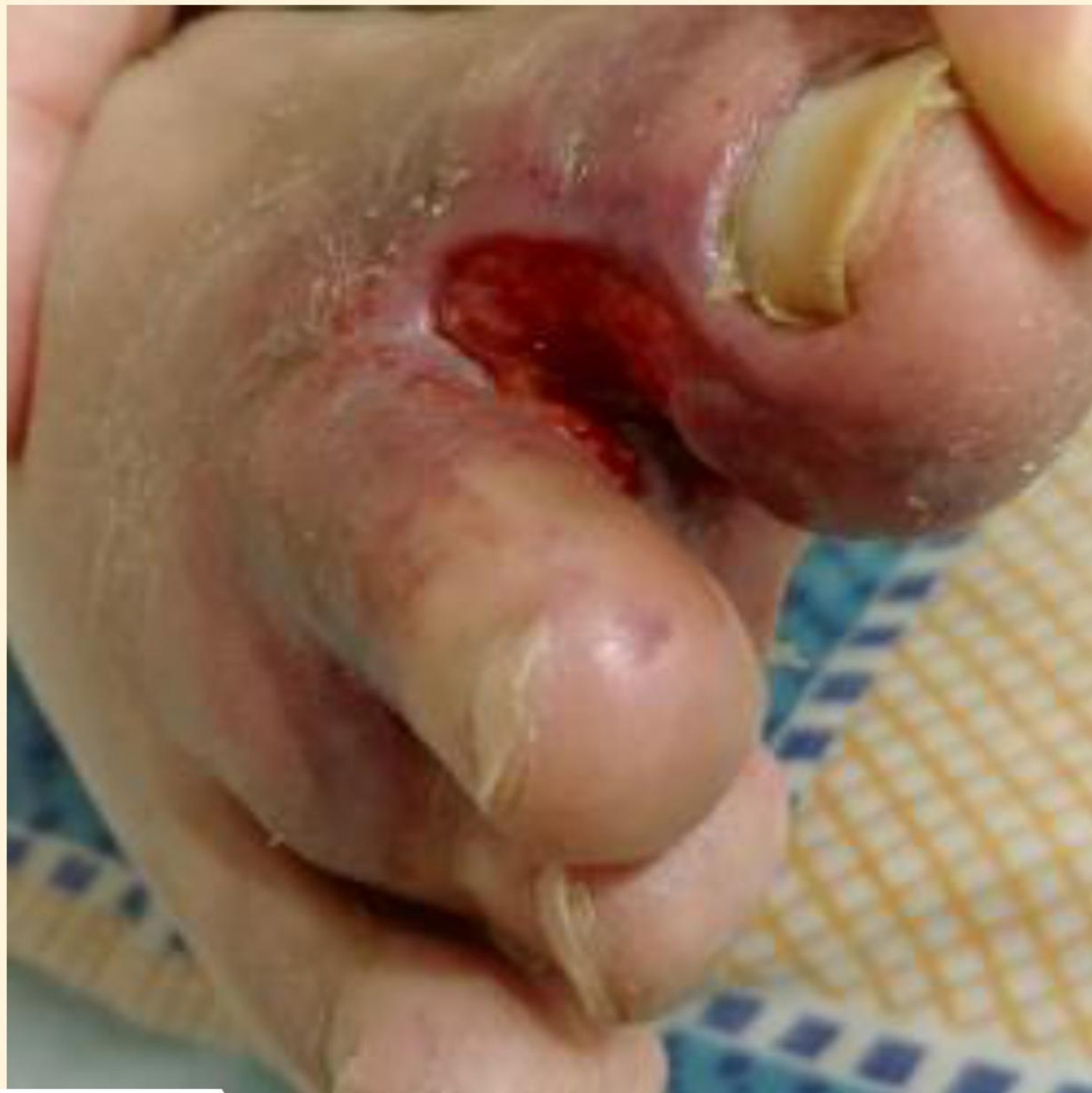

► WEEK 3



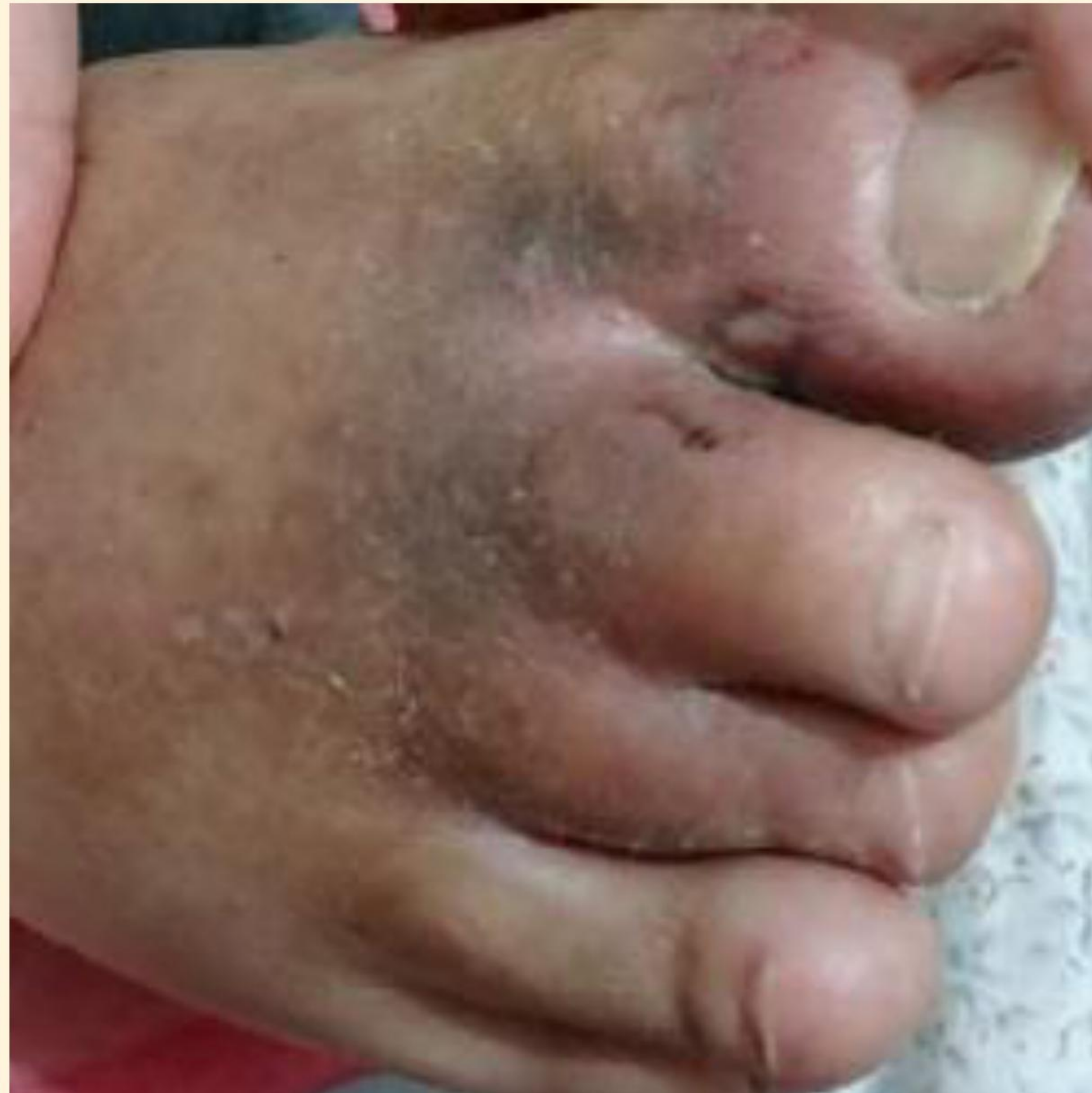

► WEEK 4



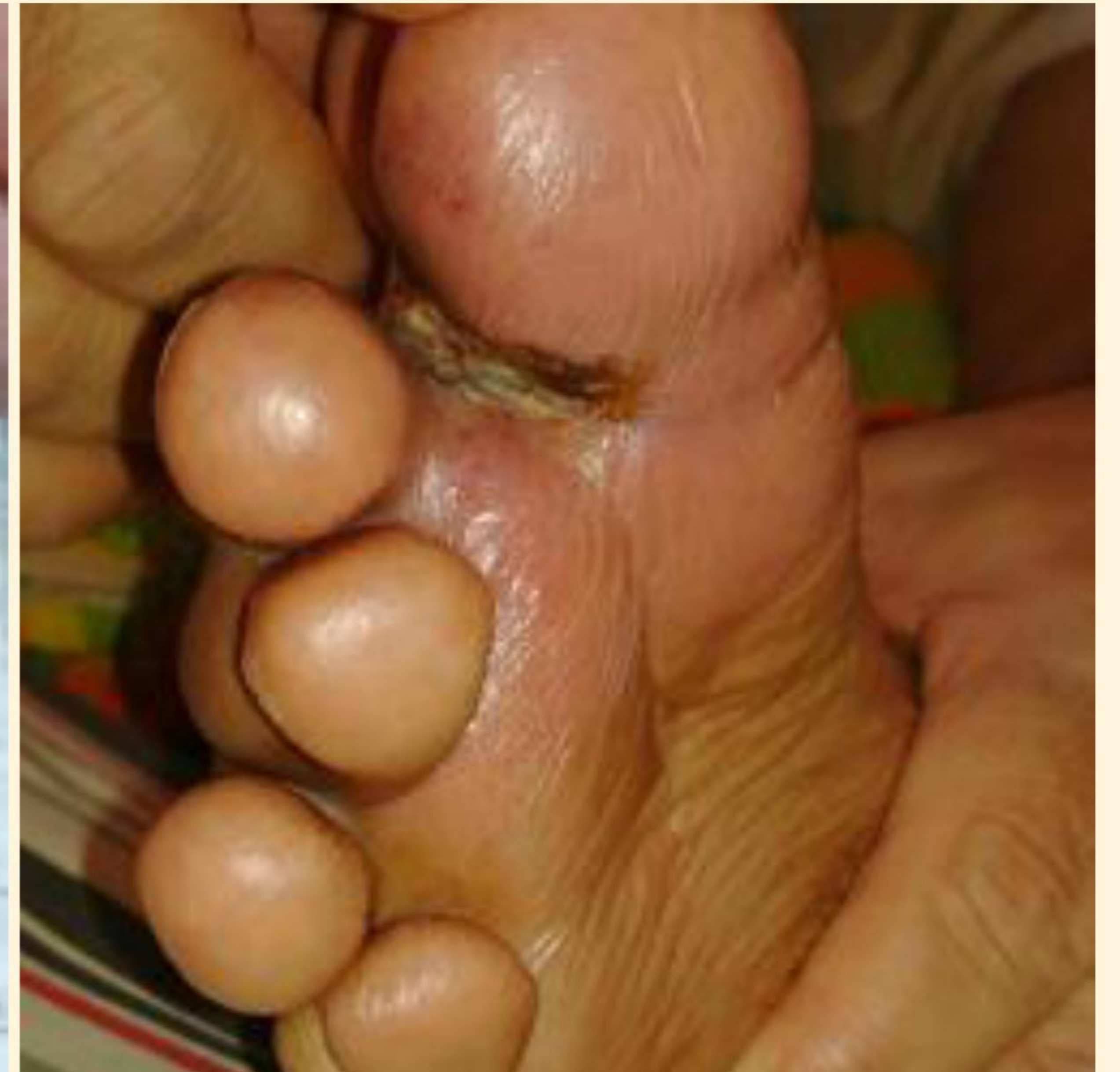

► WEEK 5



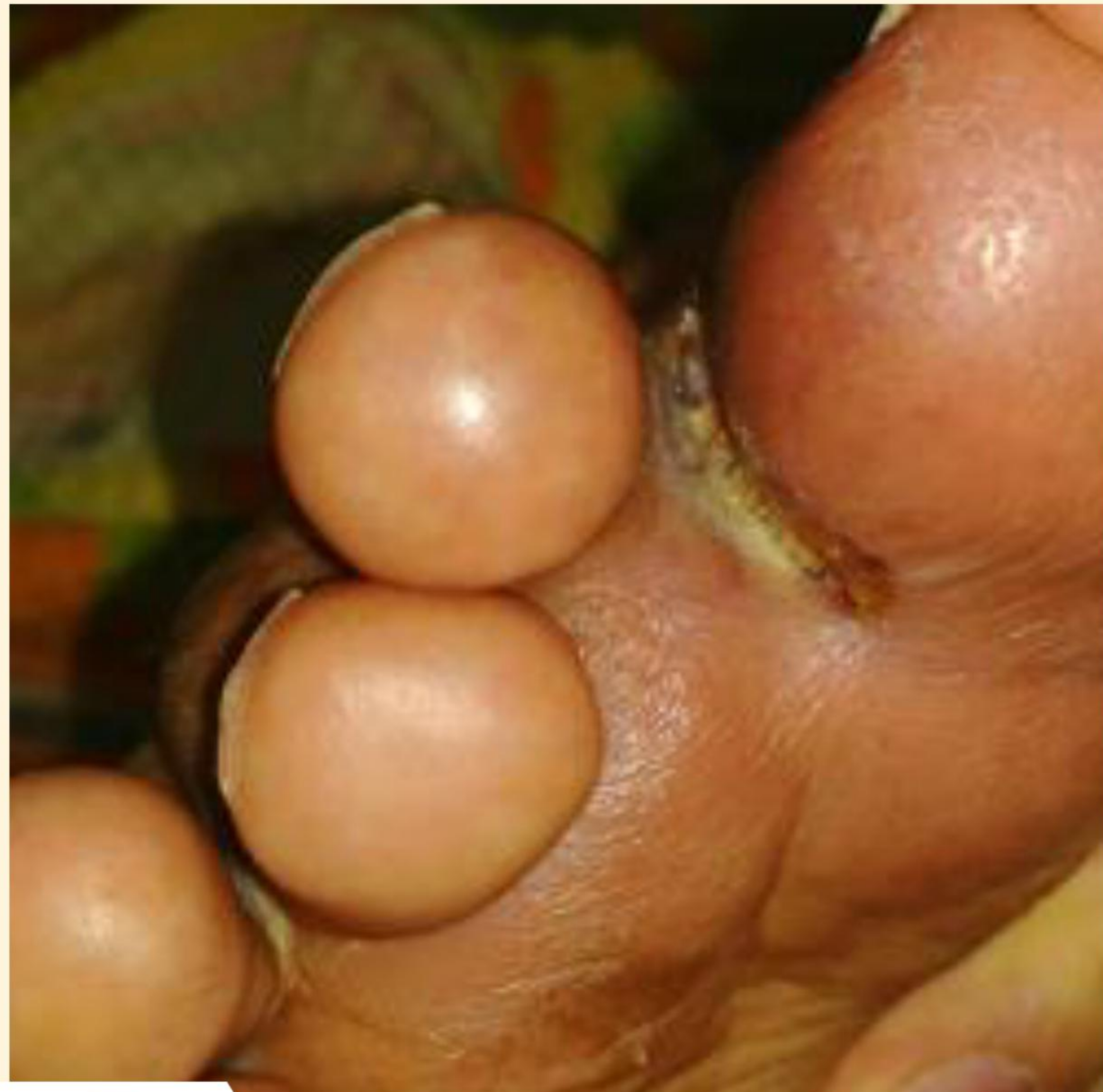

► WEEK 6

