

A PRESSURE ULCER



- A 92 years old Immunological nerve disease patient
- Suffers from a venous ulcer for a period of more than 6 months
- Treated at a community patient wound clinic, followed by a hospital in- patient clinic.
- Treated with Saline water, iodine, Flaminal and silver dressings with no successes
- Treated at home with Dermaden[®], once a day between 06.06.2019 - 13.08.2019, with a weekly house visit of a wound nurse

06/06/2019

BEGINNING OF TREATMENT

► 06.06.2019



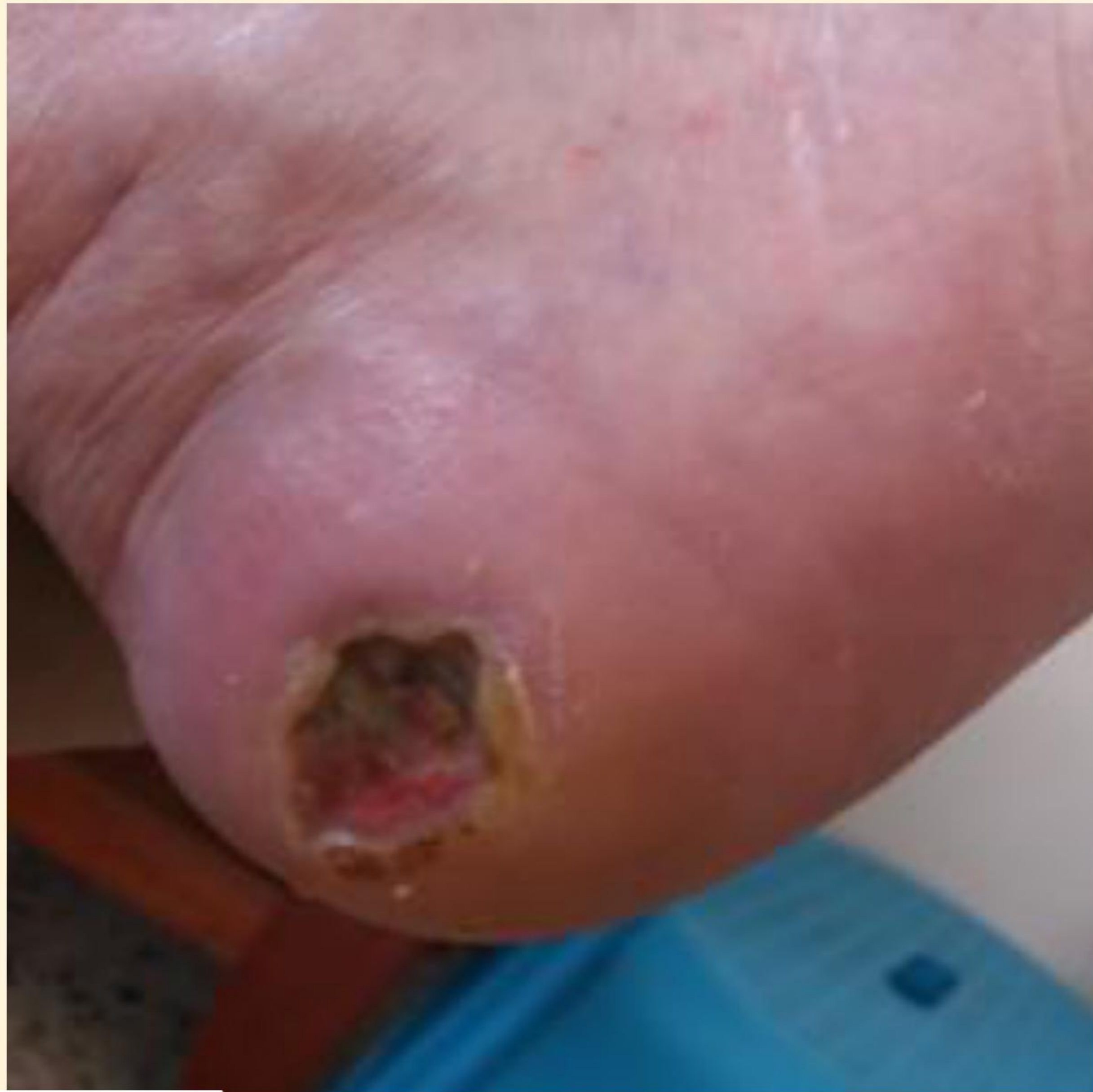

► 13.06.2019



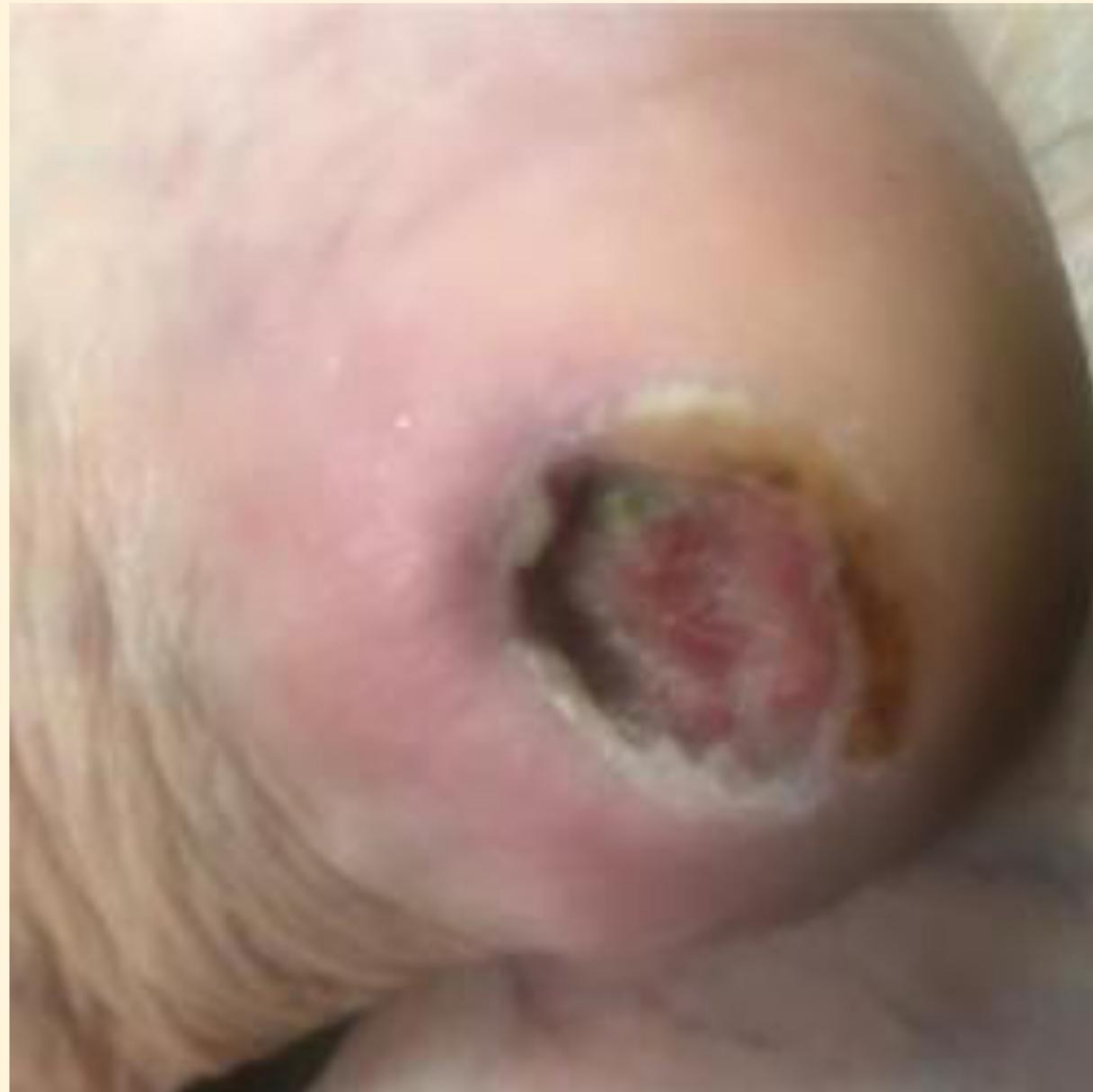

► 20.06.2019



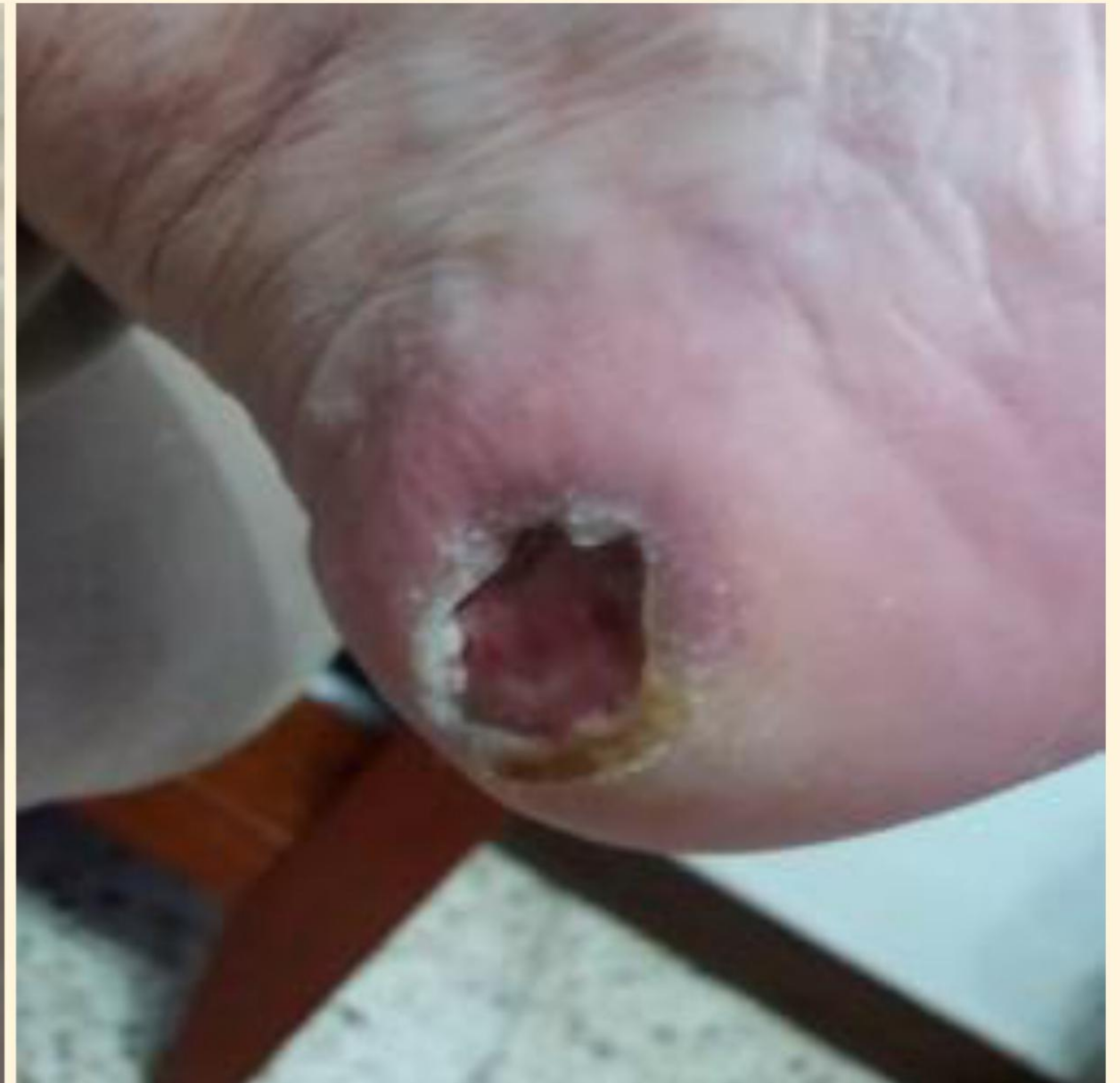

► 27.06.2019



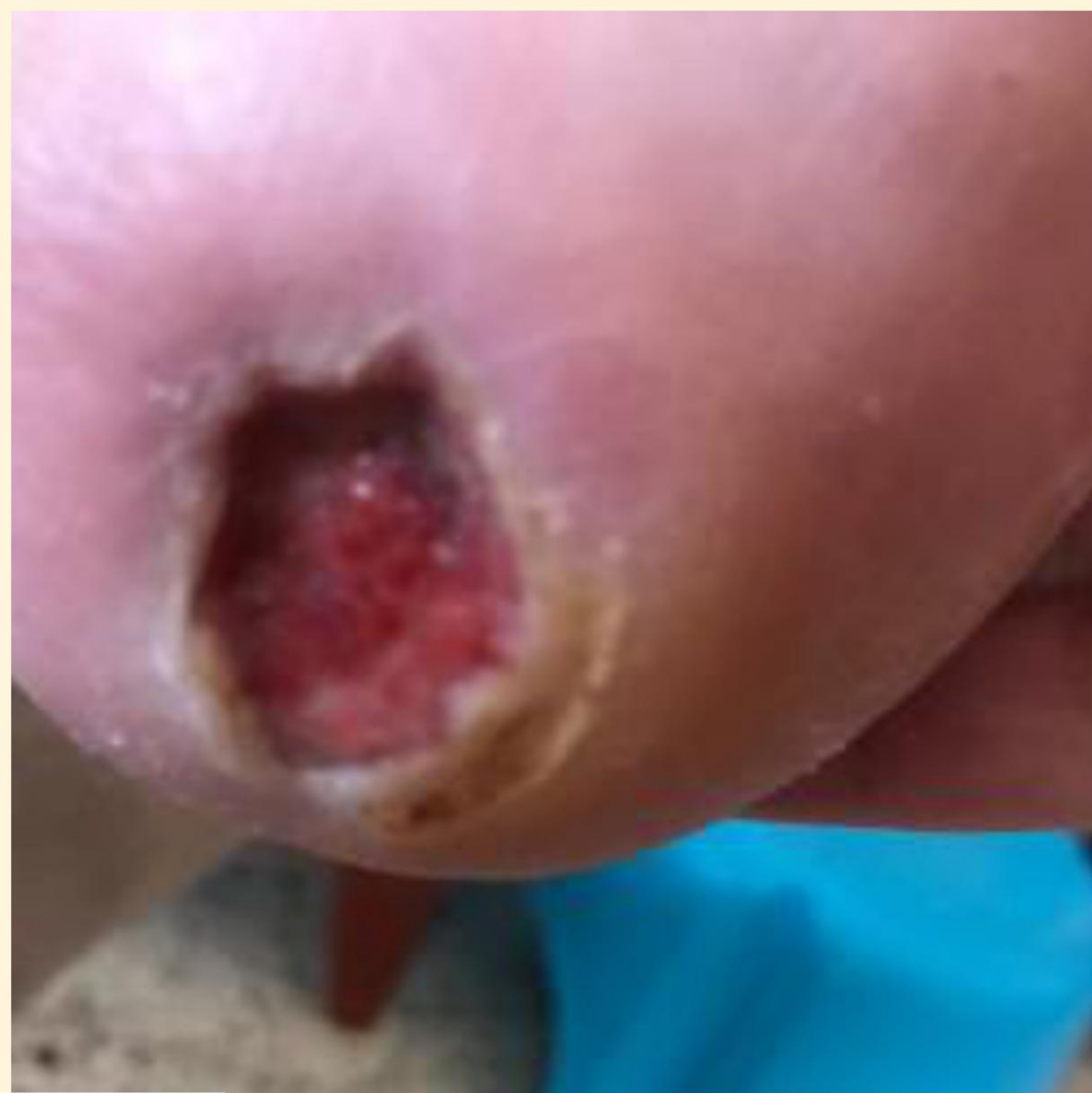

► 04.07.2019



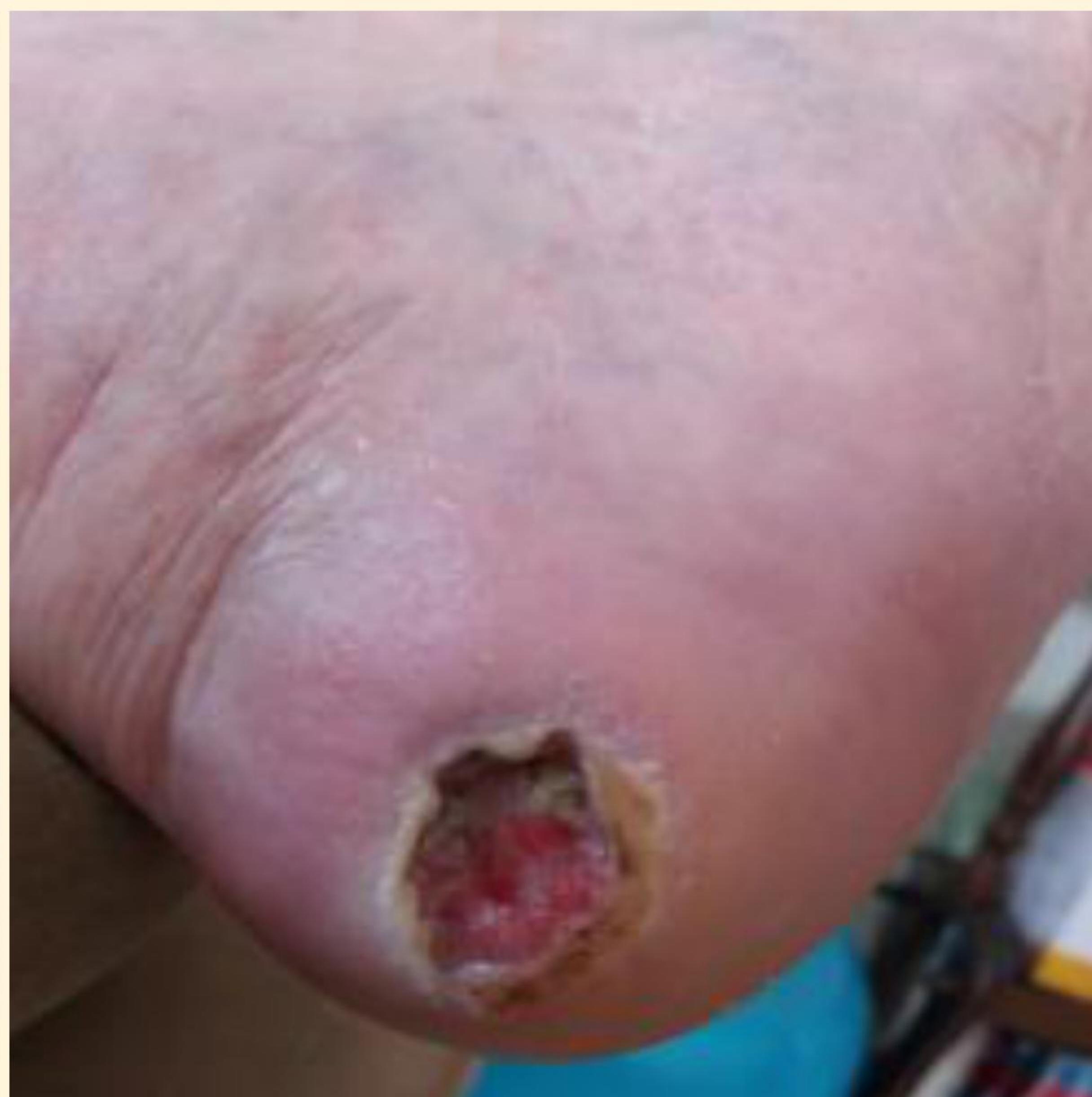

► 11.07.2019



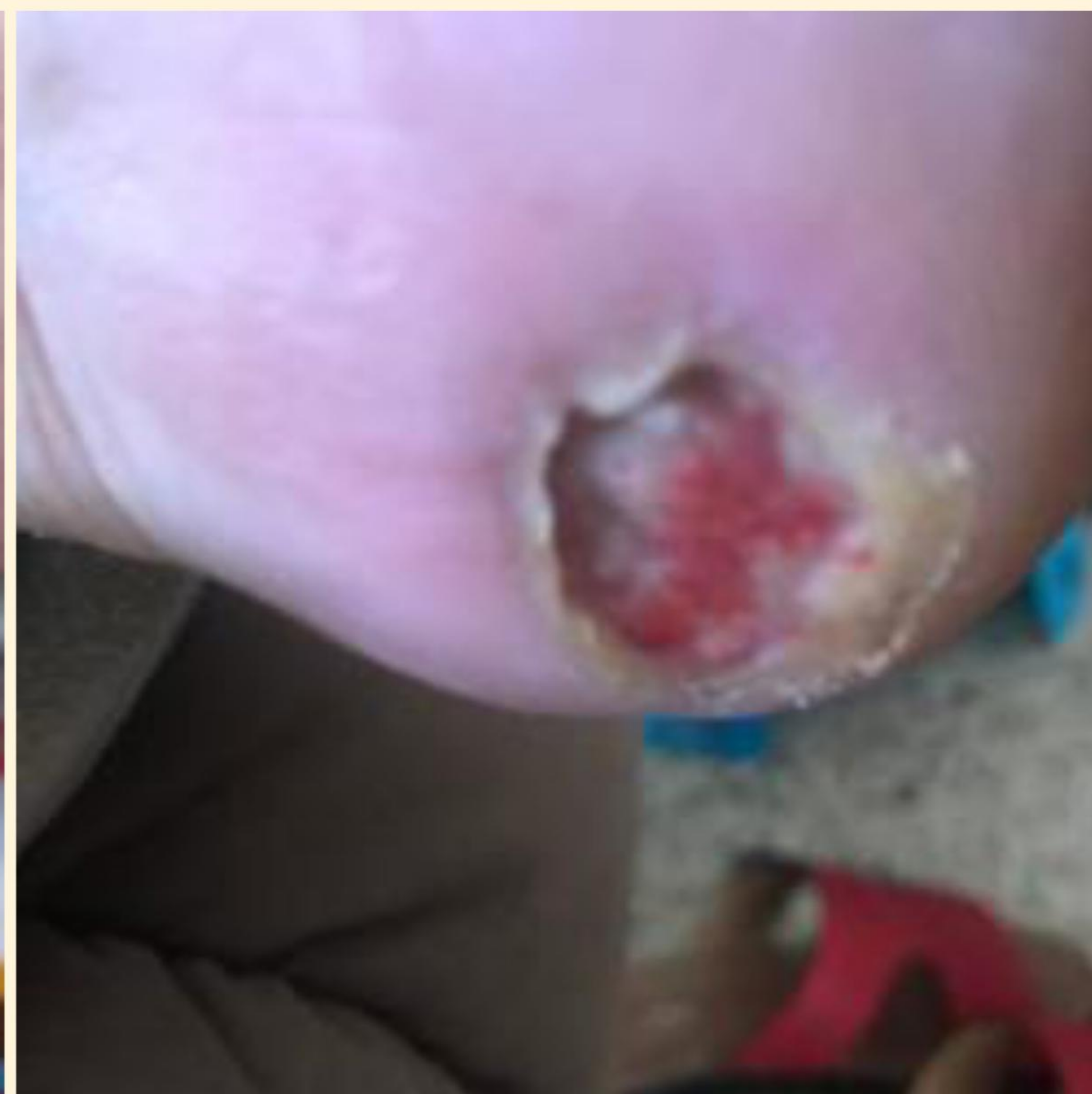

► 18.07.2019



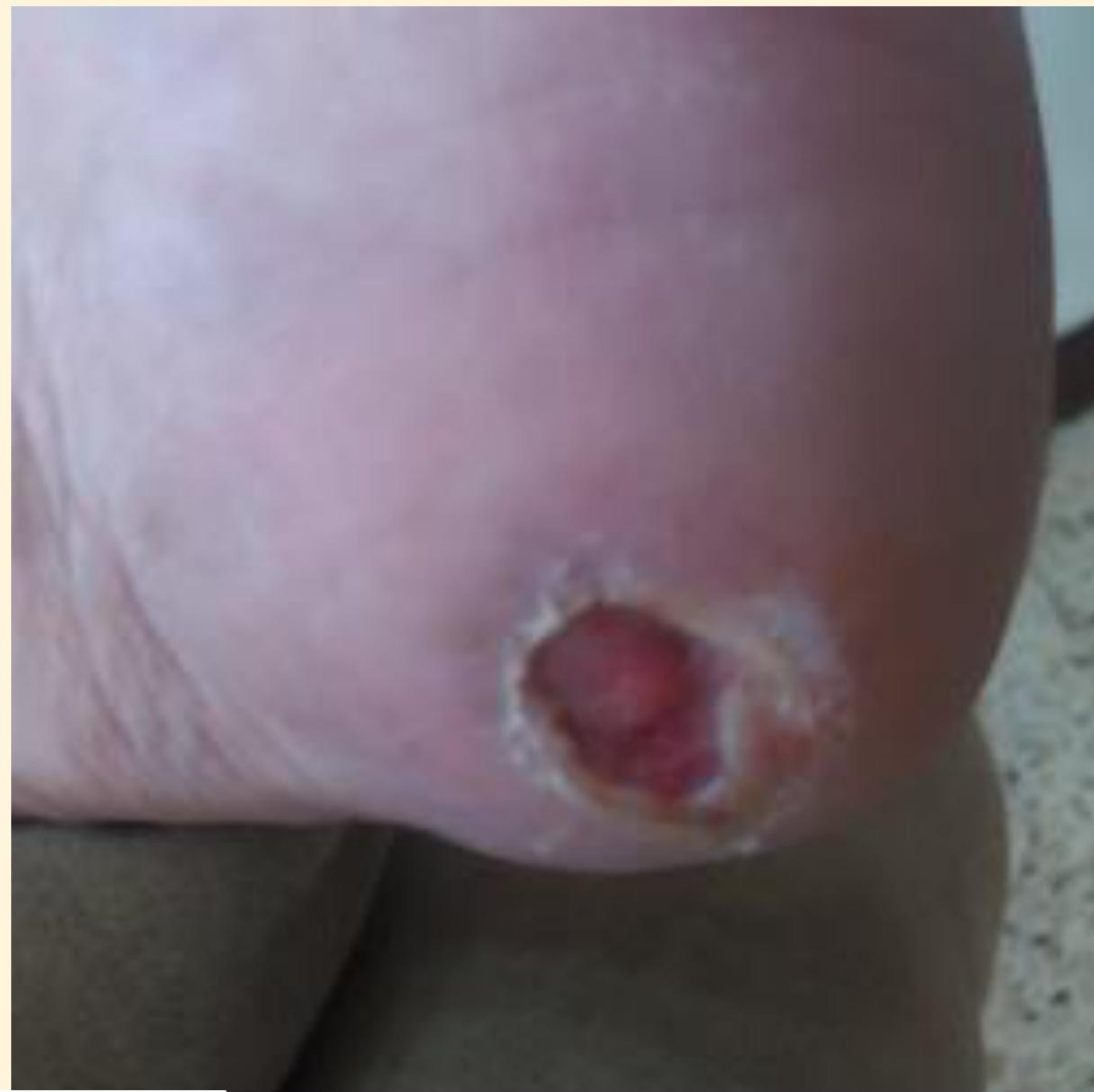

► 25.07.2019



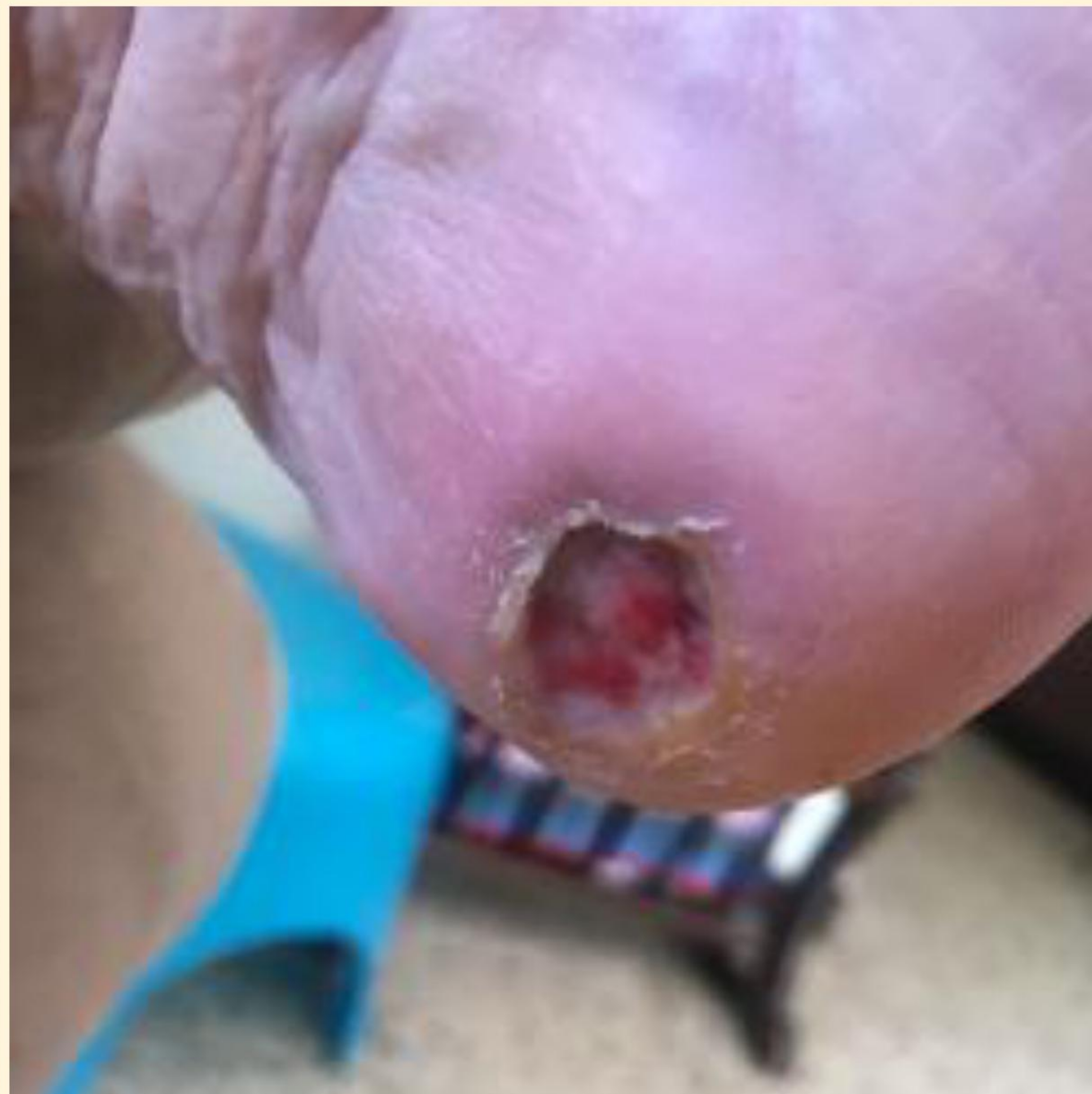

► 01.08.2019



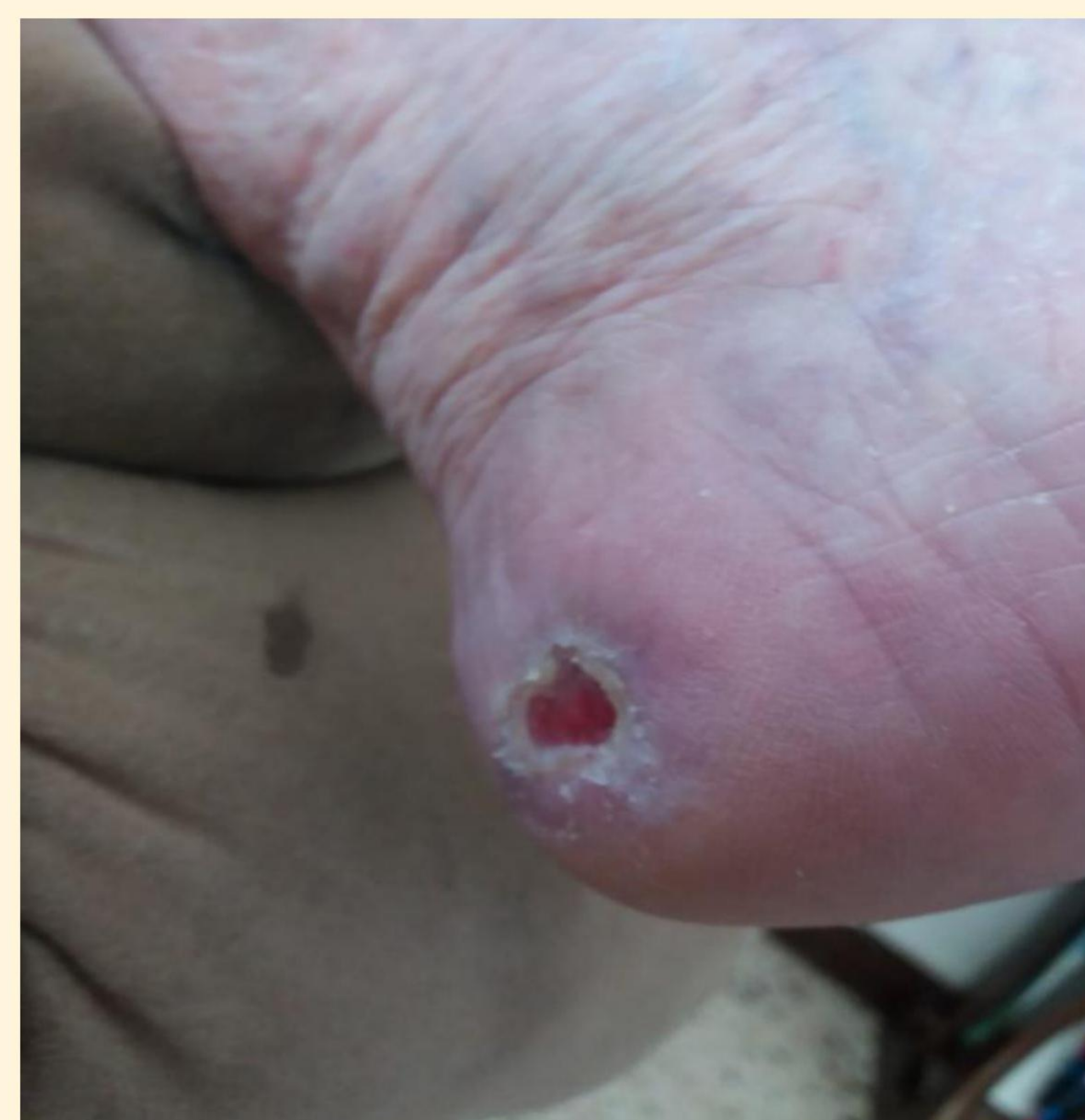

20/08/2019

END OF TREATMENT

► 08.08.2019



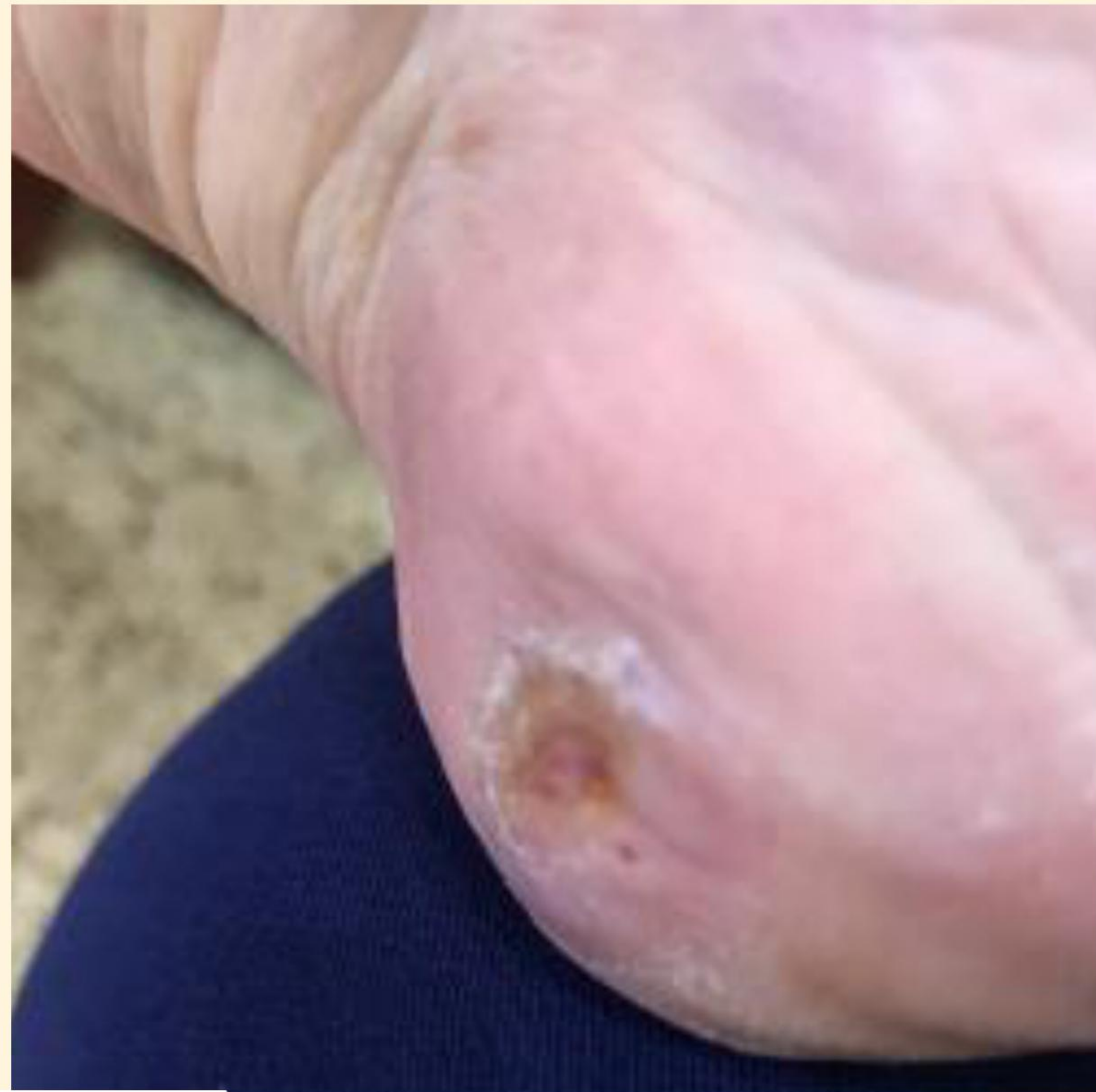

► 13.08.2019



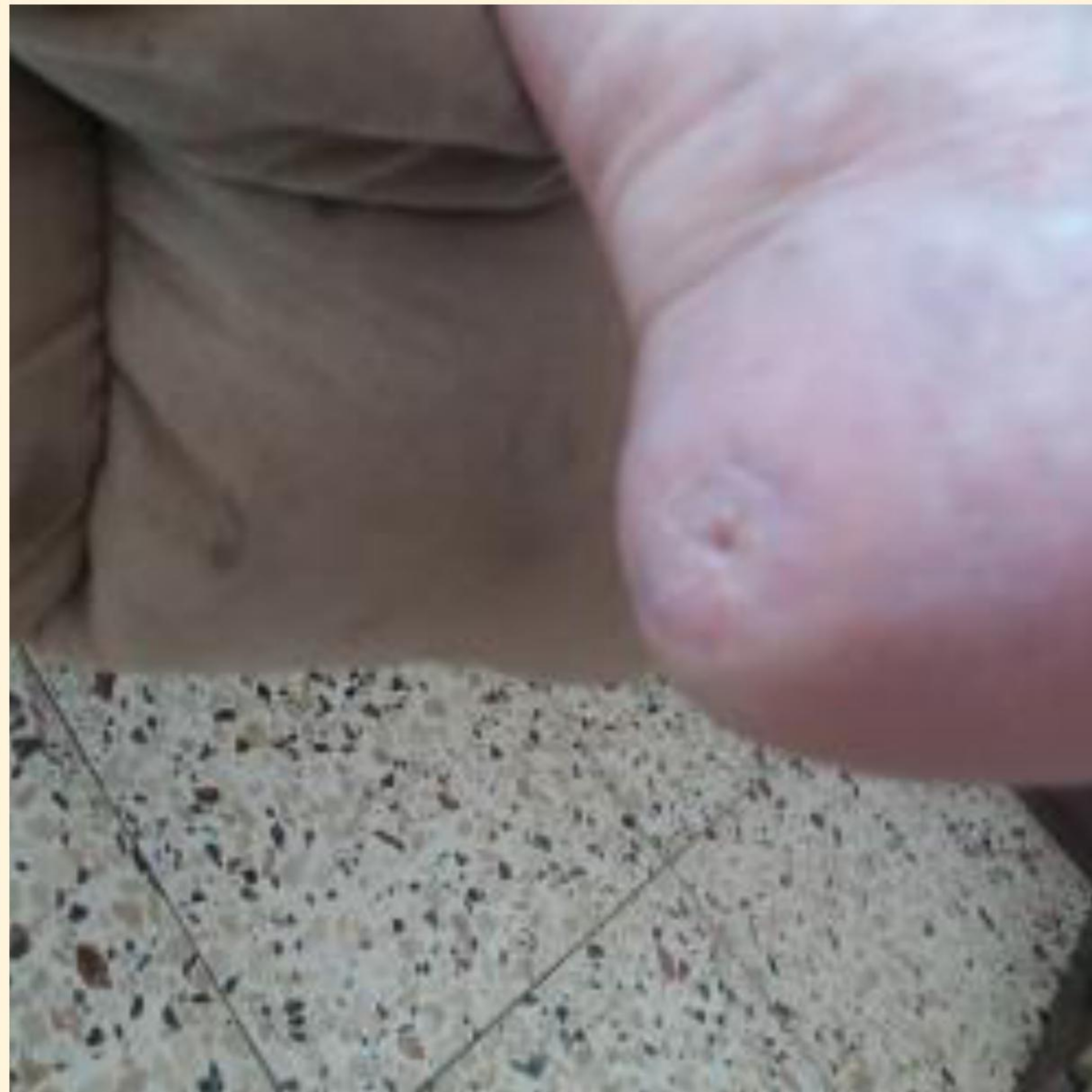

► 20.08.2019

